CRC #2

Case 1:

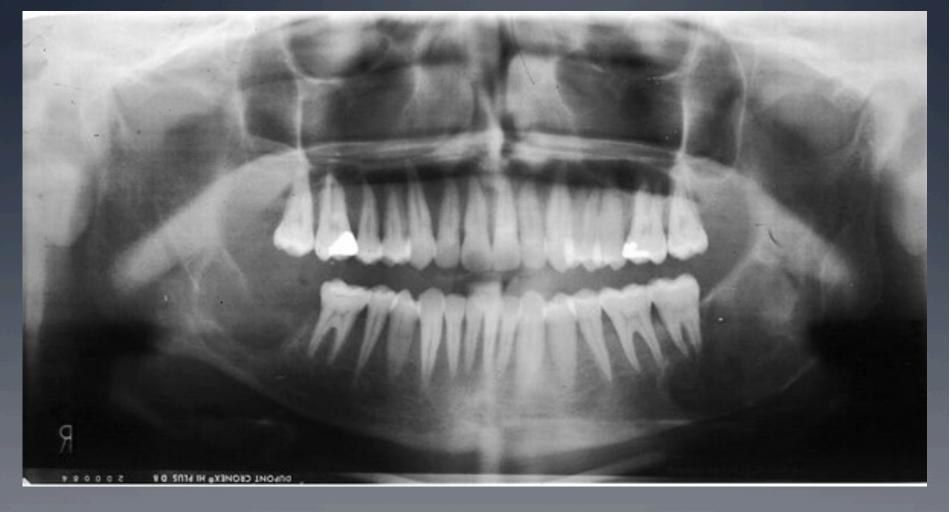

- 1. The panoramic image is of a 45 year old male , who presented with bilateral mandibular swellings. Describe the radiographic findings.
- 2. What is your differential diagnosis for this patient?

Case 2:

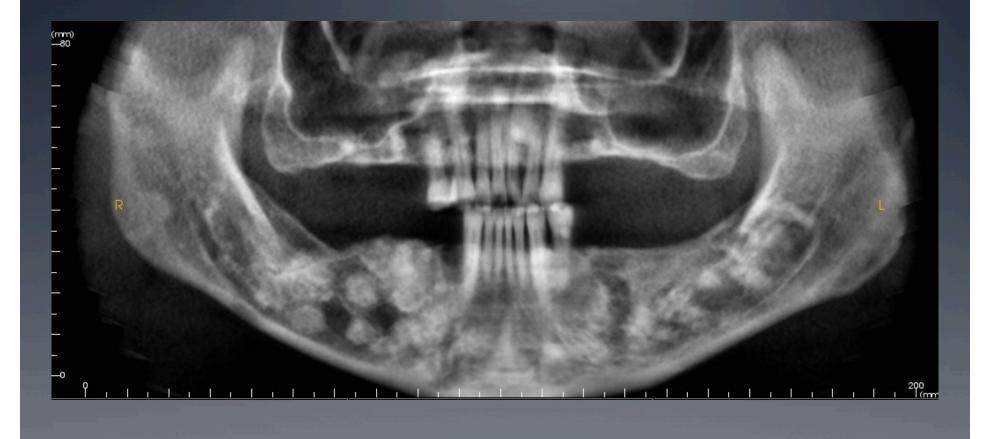

What type of radiographic image is this? Describe the radiographic appearance of this lesion.

Case 3:

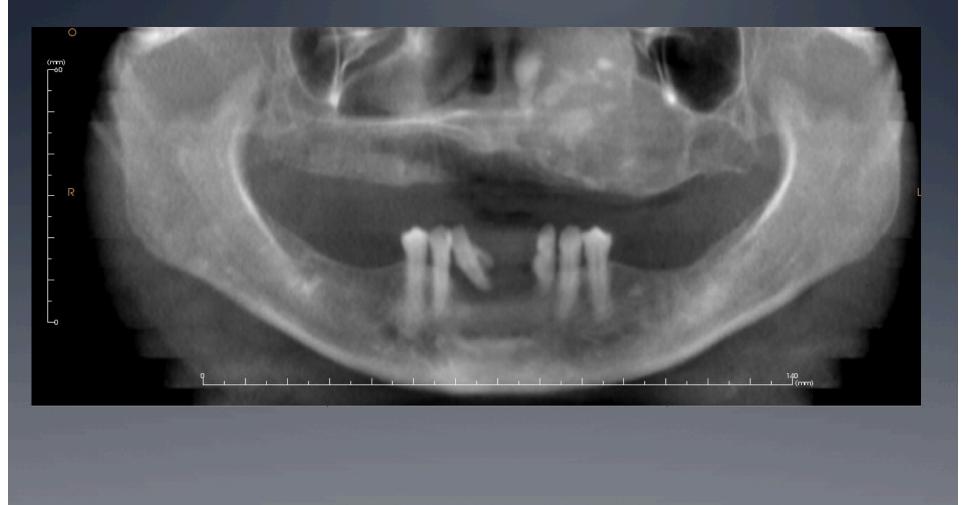

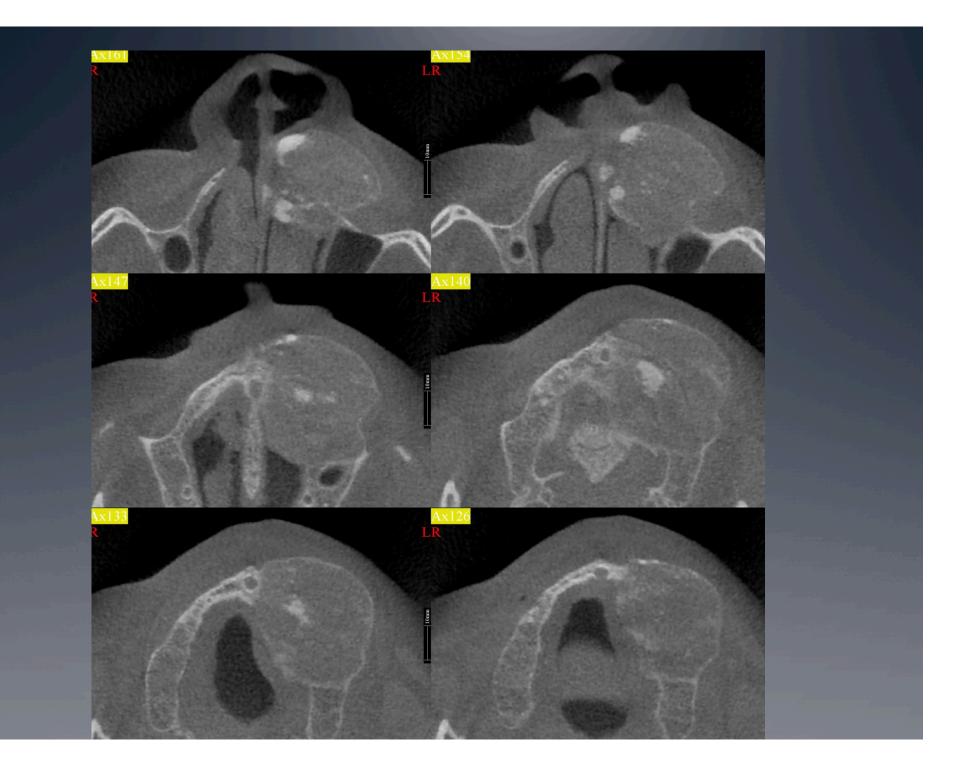

- 1. Identify the radiographic modalities.
- 2. Describe the significant radiographic findings and give your impression.

Case 4:

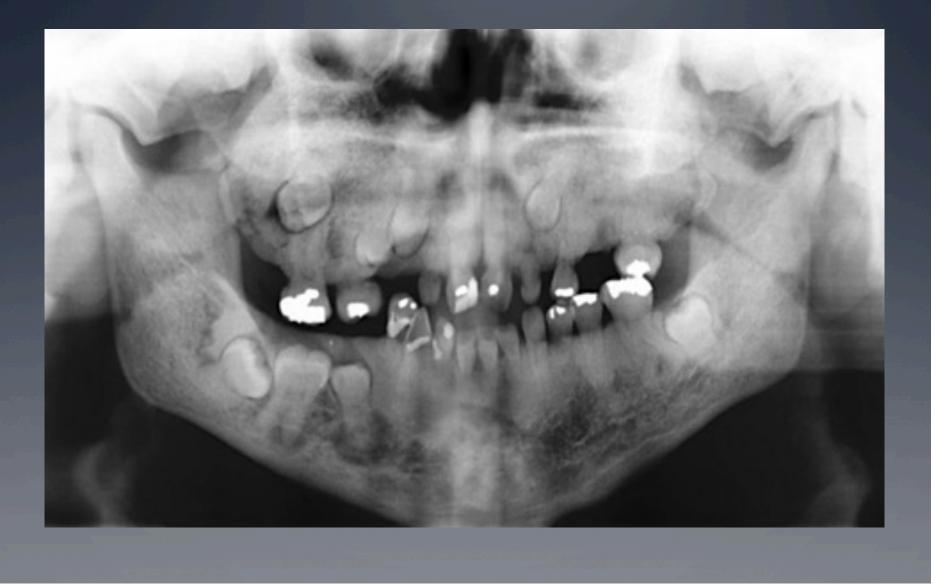

- 1. A 48 year old female patient presented for a routine dental exam. Describe the radiographic findings.
- 2. What could be a potential complication associated with any dental treatment on this patient?

Case 5:

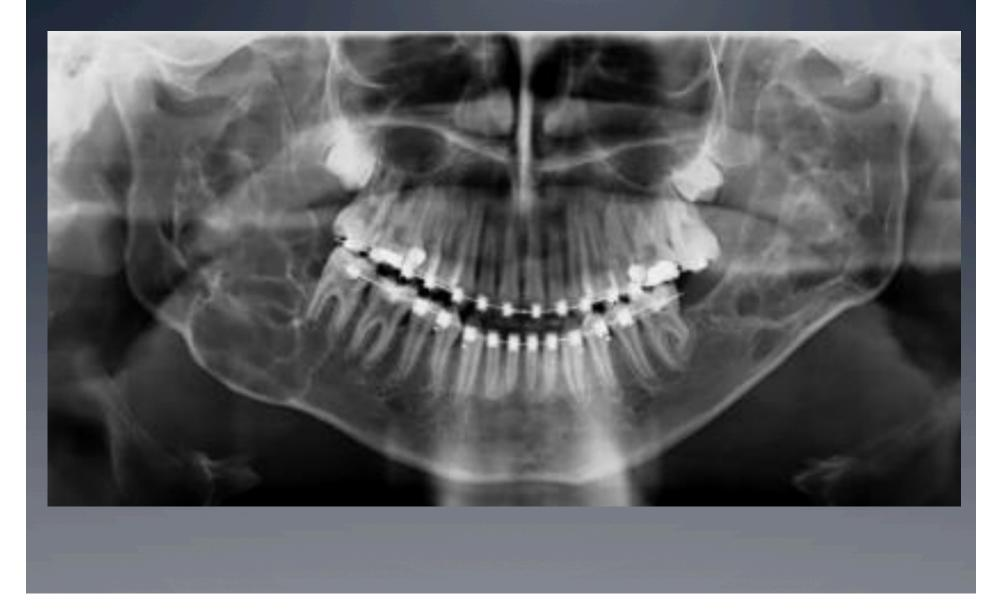

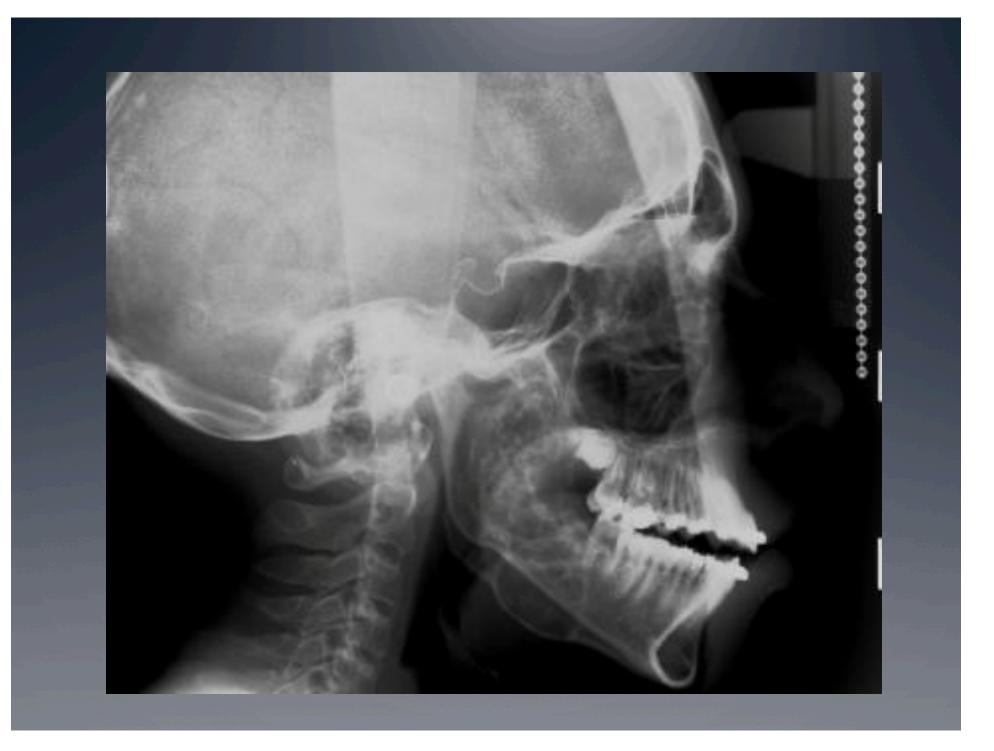

- 1. Describe the radiographic findings. What is your impression?
- 2. How would you manage this case?

Case 6:

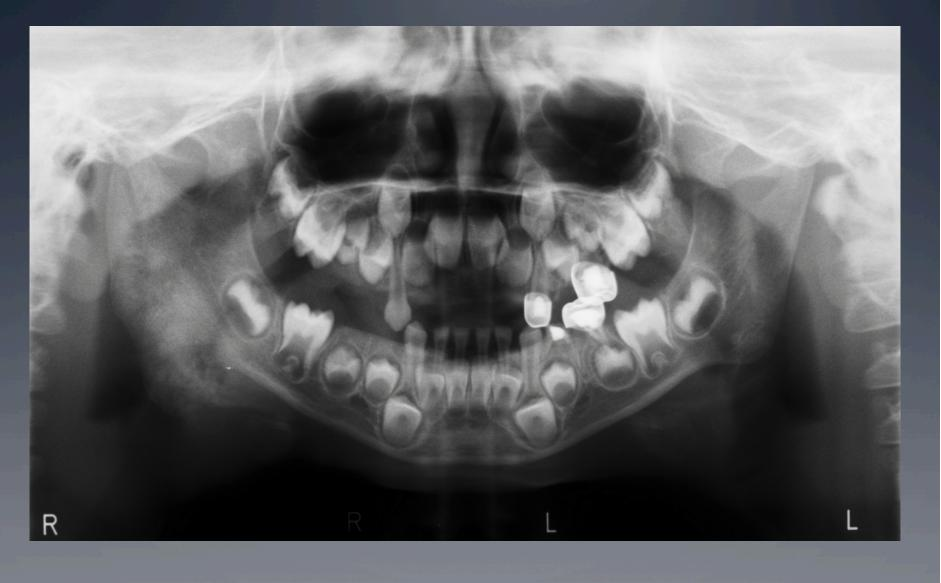

1. A 5 year old boy, presented with unilateral swelling in the posterior mandible. Describe the radiographic appearance of the lesion.

2. How would this lesion be treated?

Case 7:

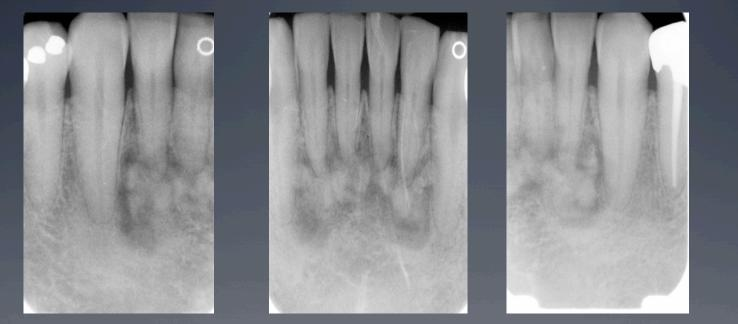

1. What ' abnormality' do you identify in these periapicals?

Case 8:

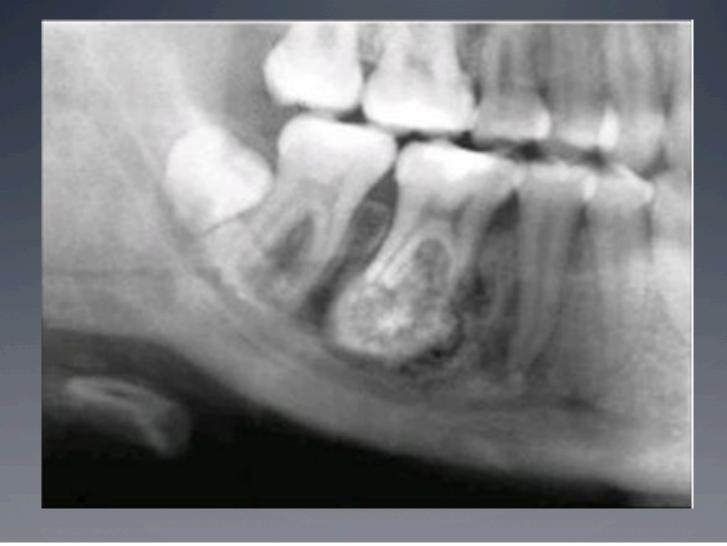

1. Describe the radiographic features. What is your impression?

Case 9:

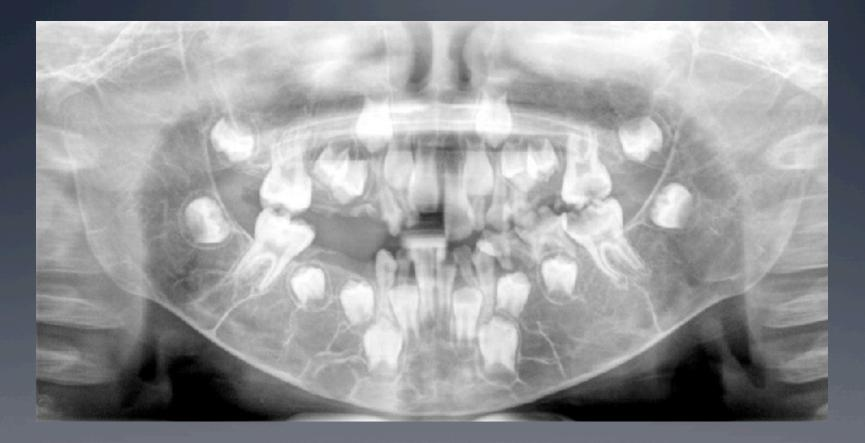

1. Describe the radiographic findings. What is your differential for this patient?