Histology of the endocrine System II

Adrenal gland

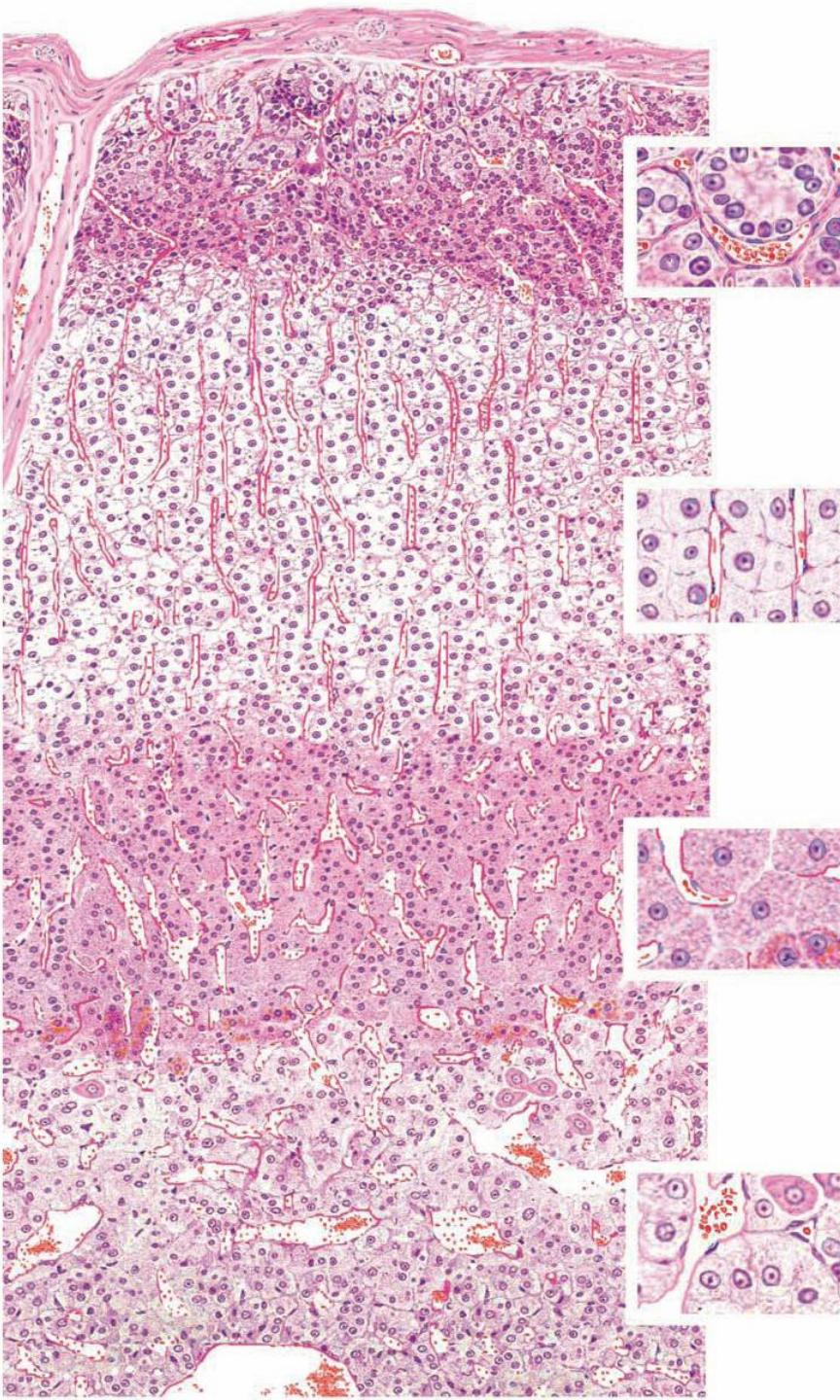

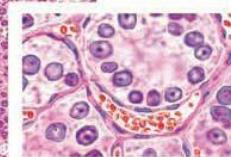

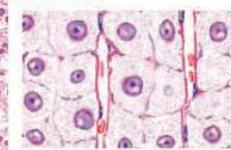

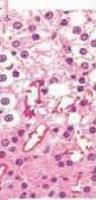

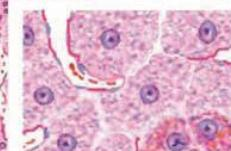

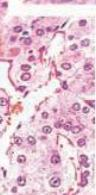

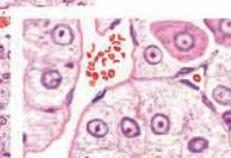

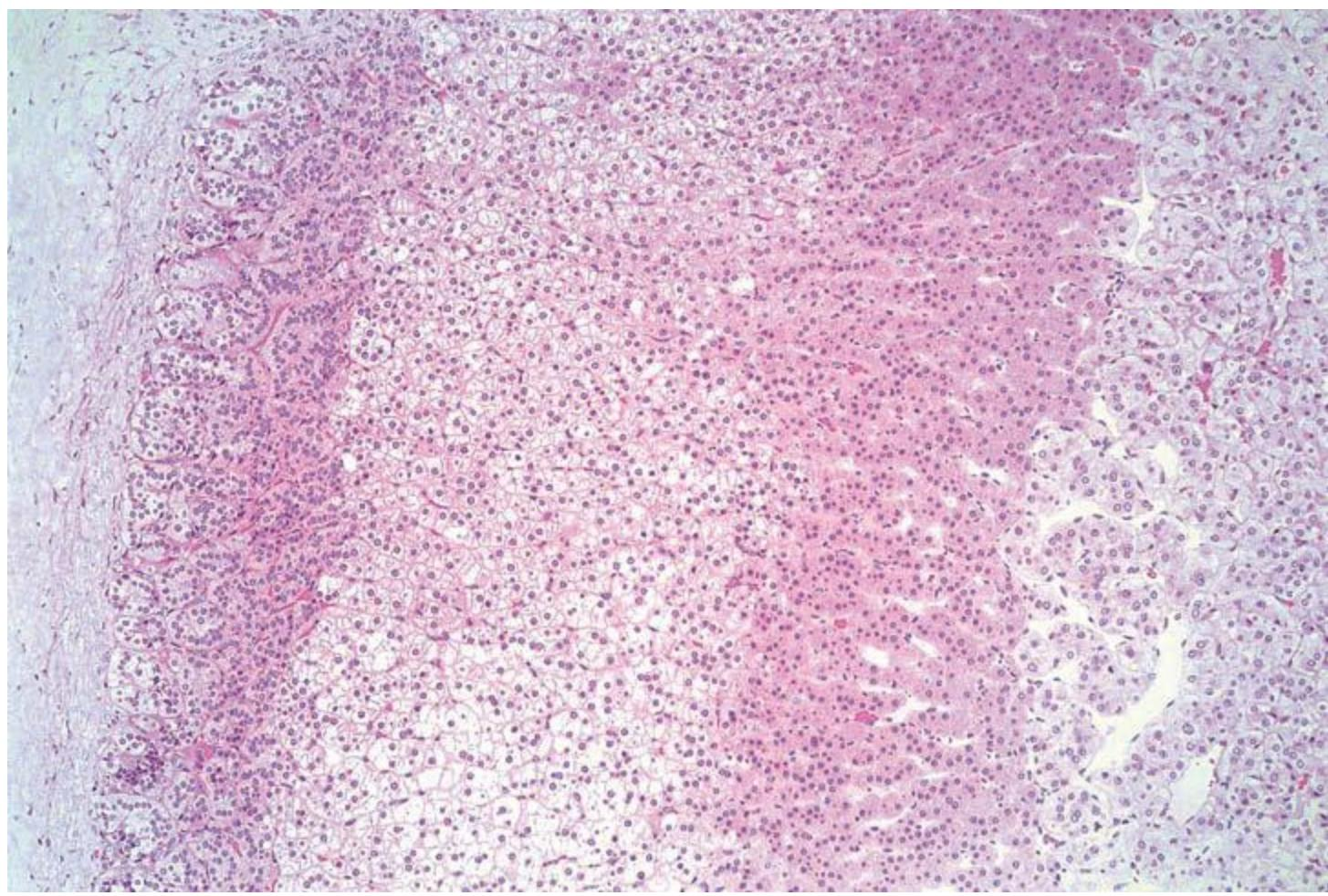

Adrenal

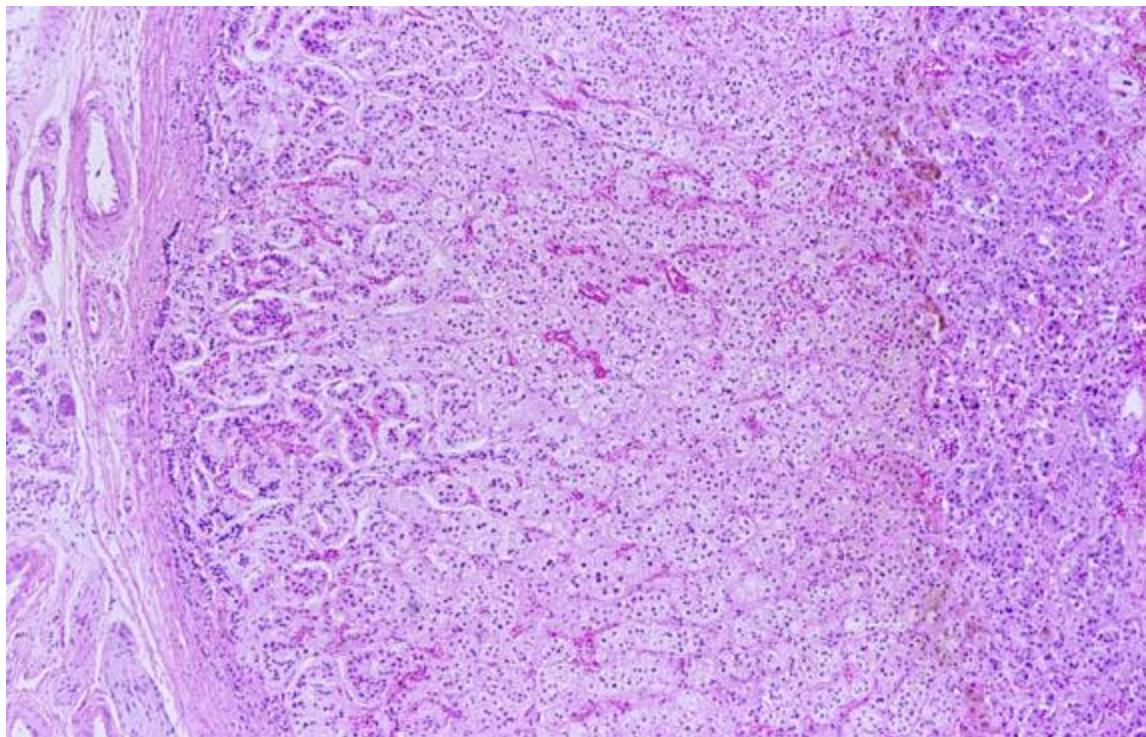

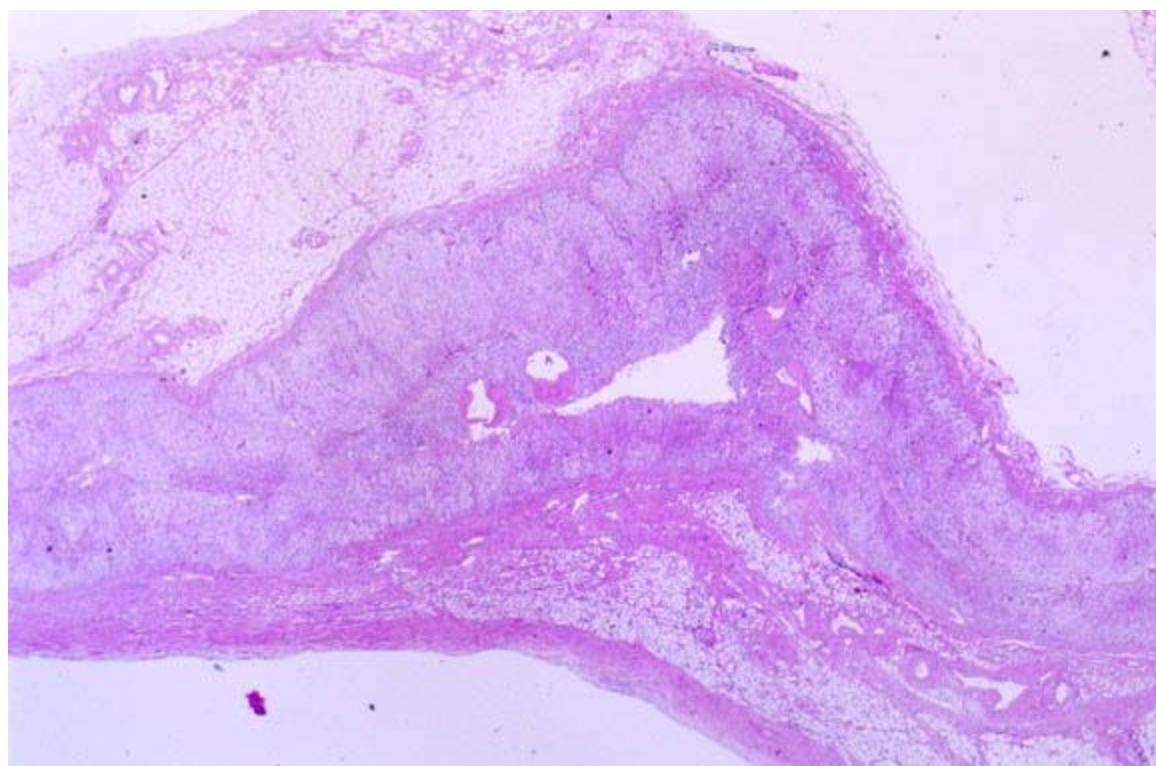

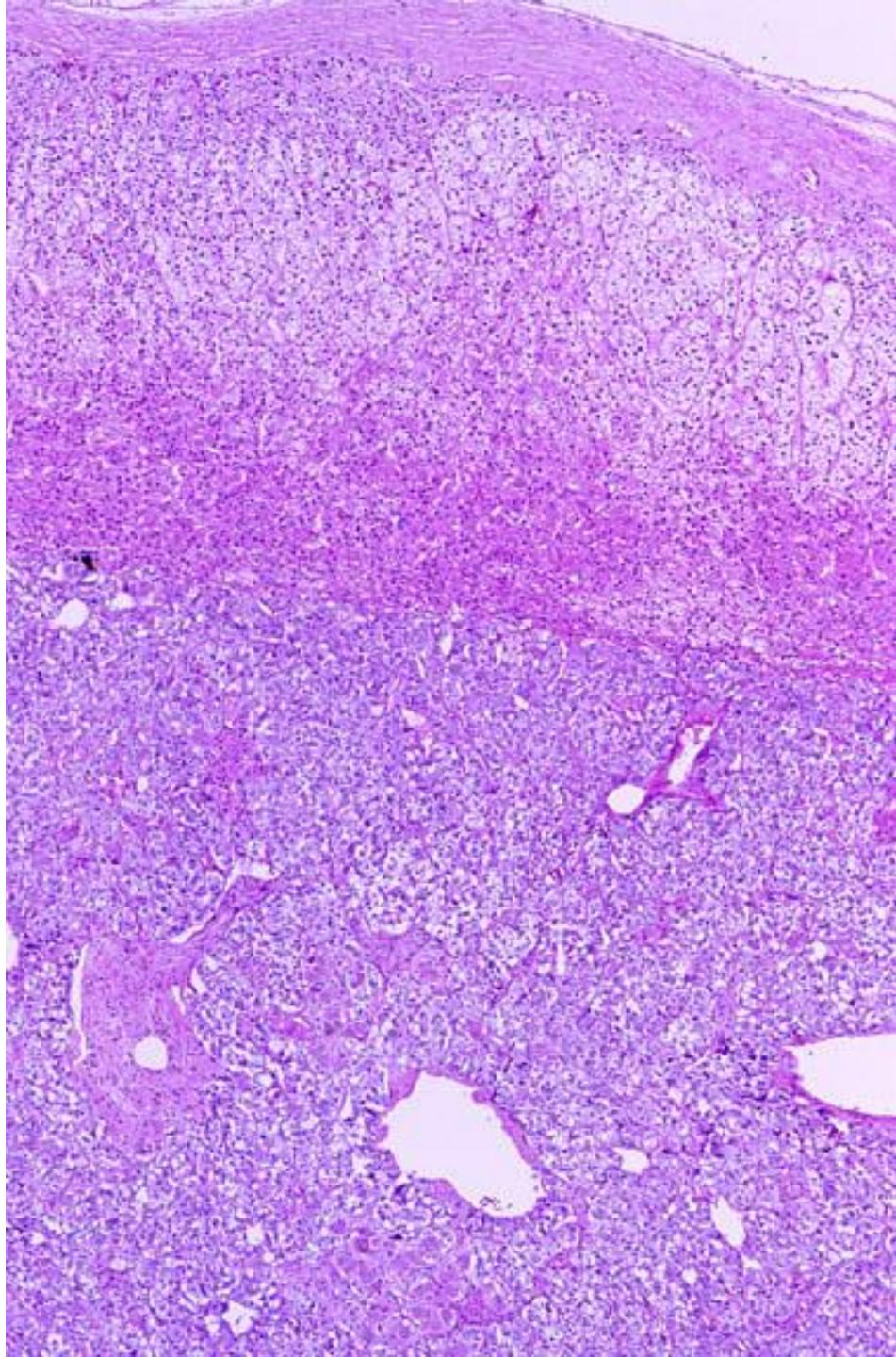

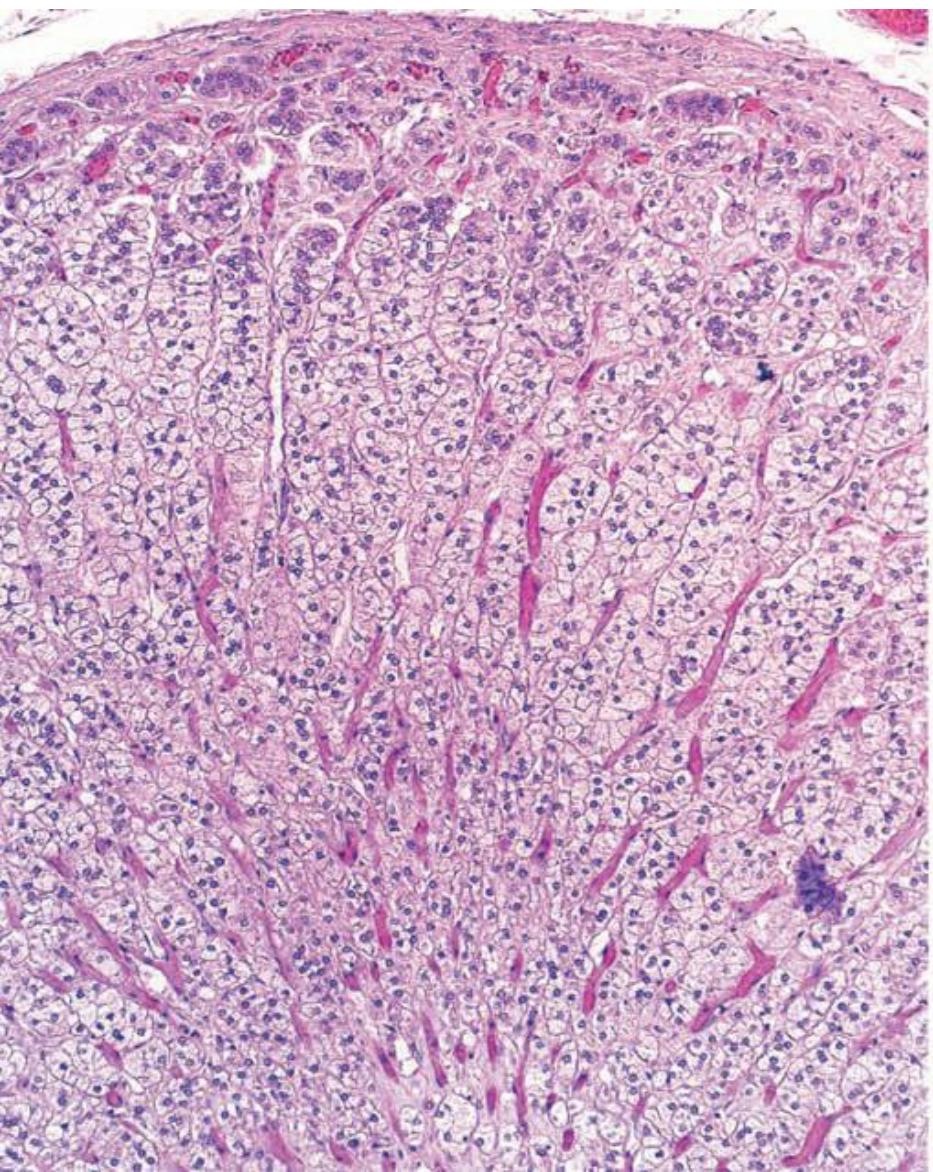

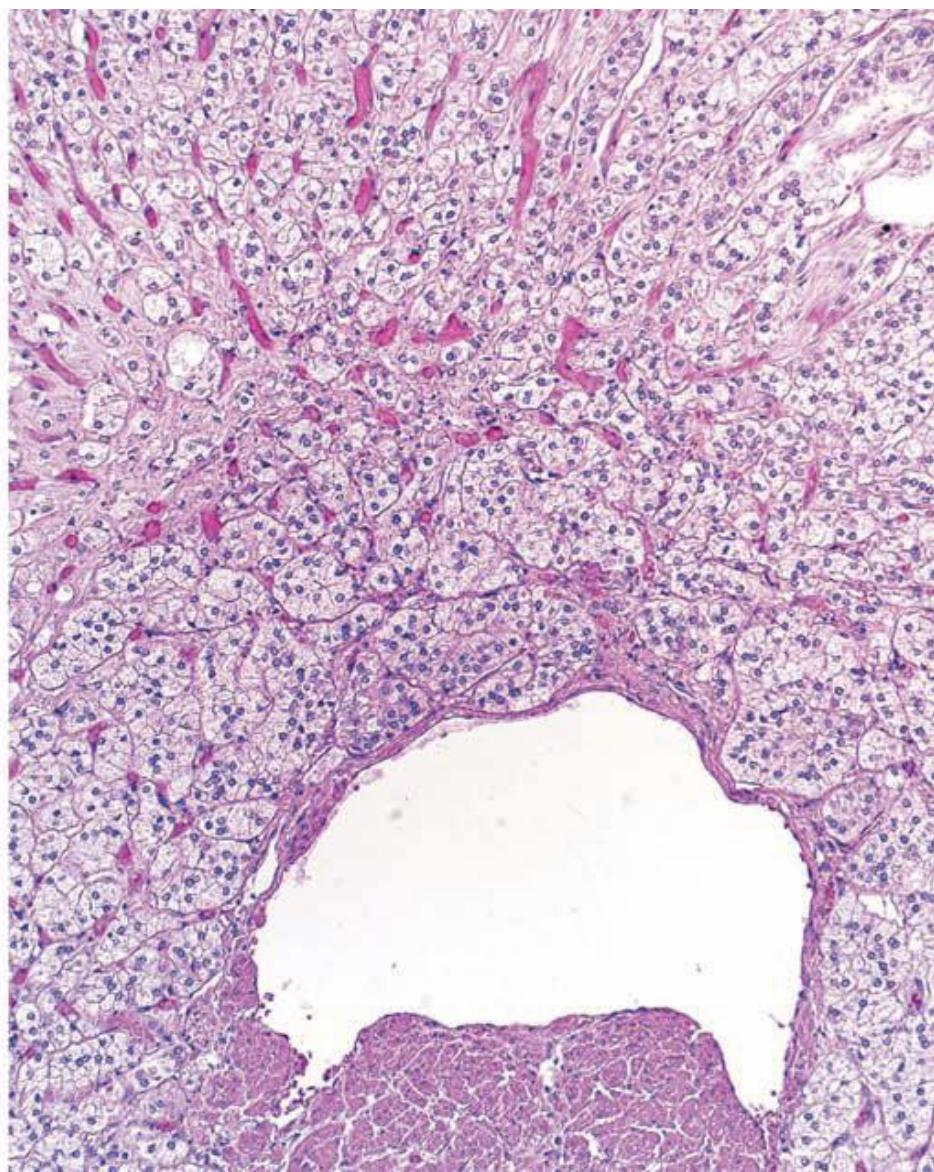

Zona glomerulosa

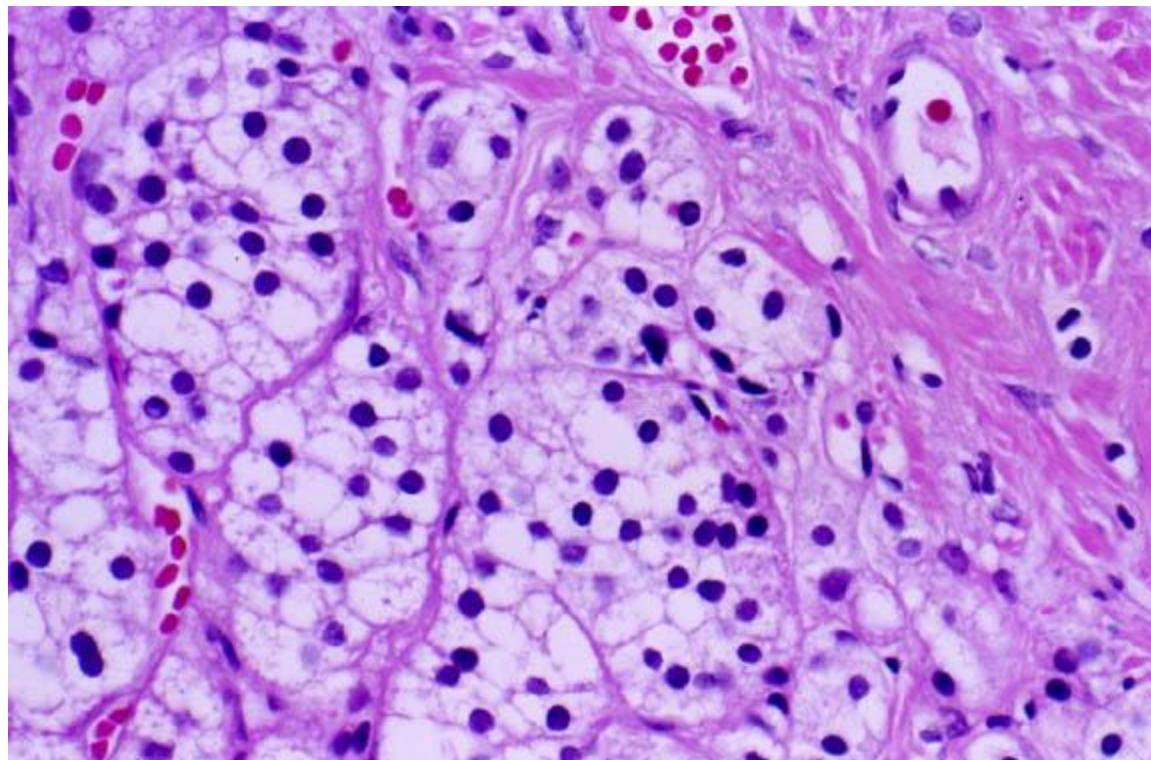

Zona fasciculata

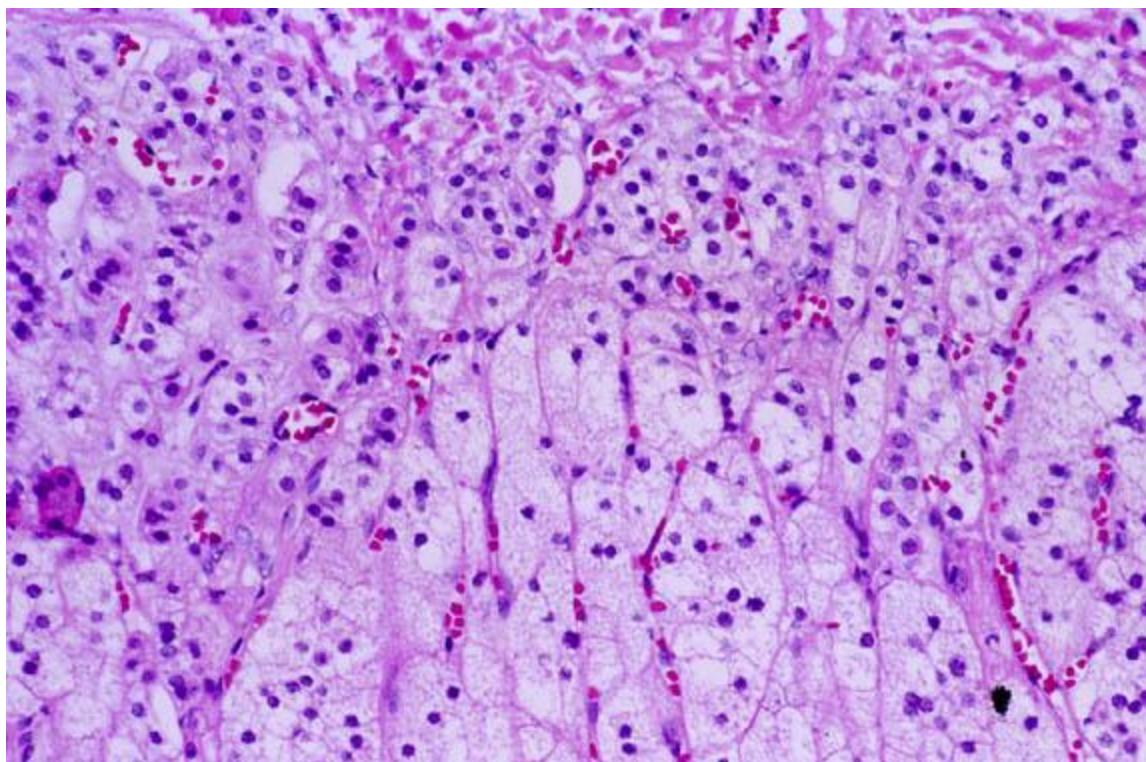

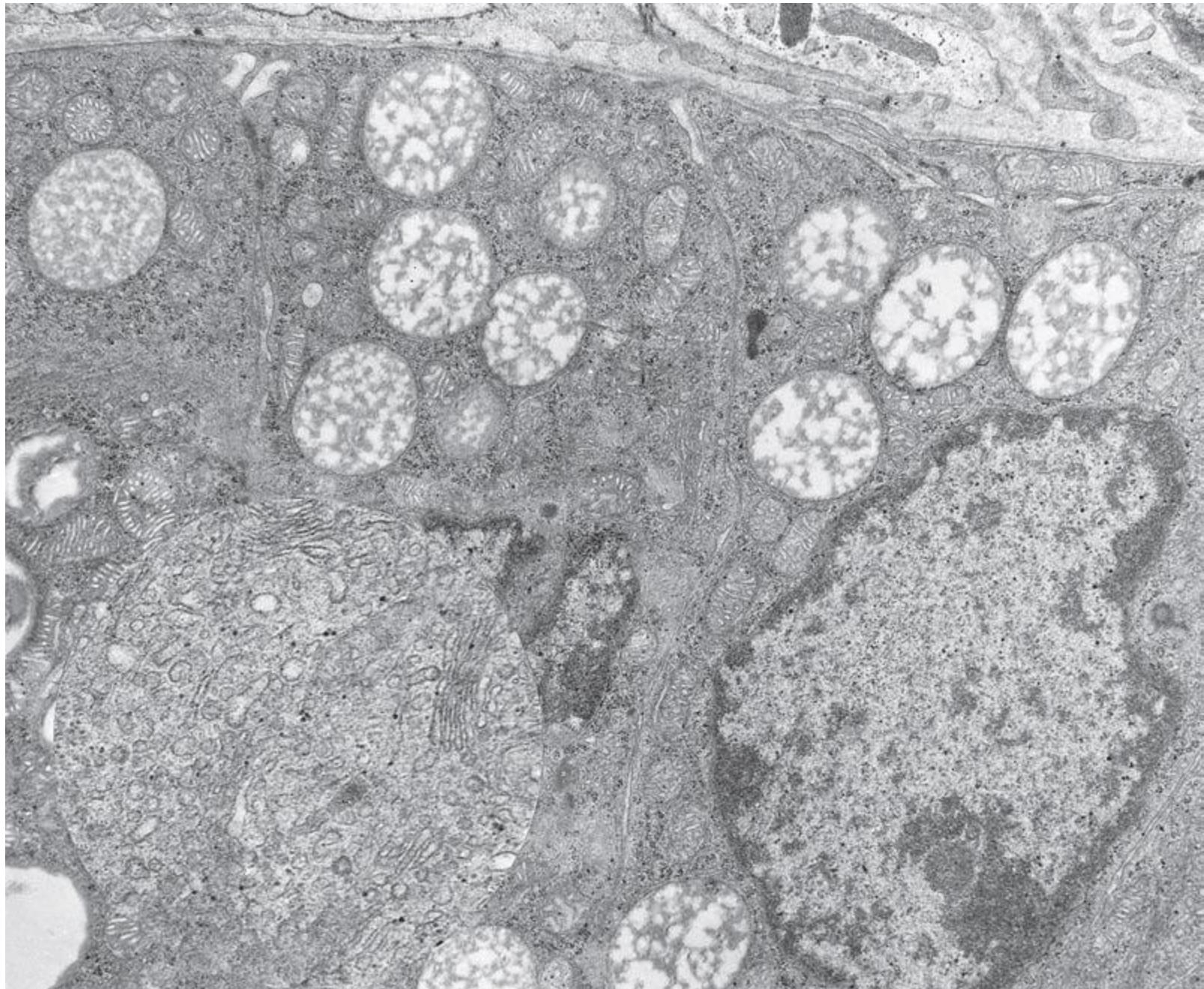

Zona reticularis

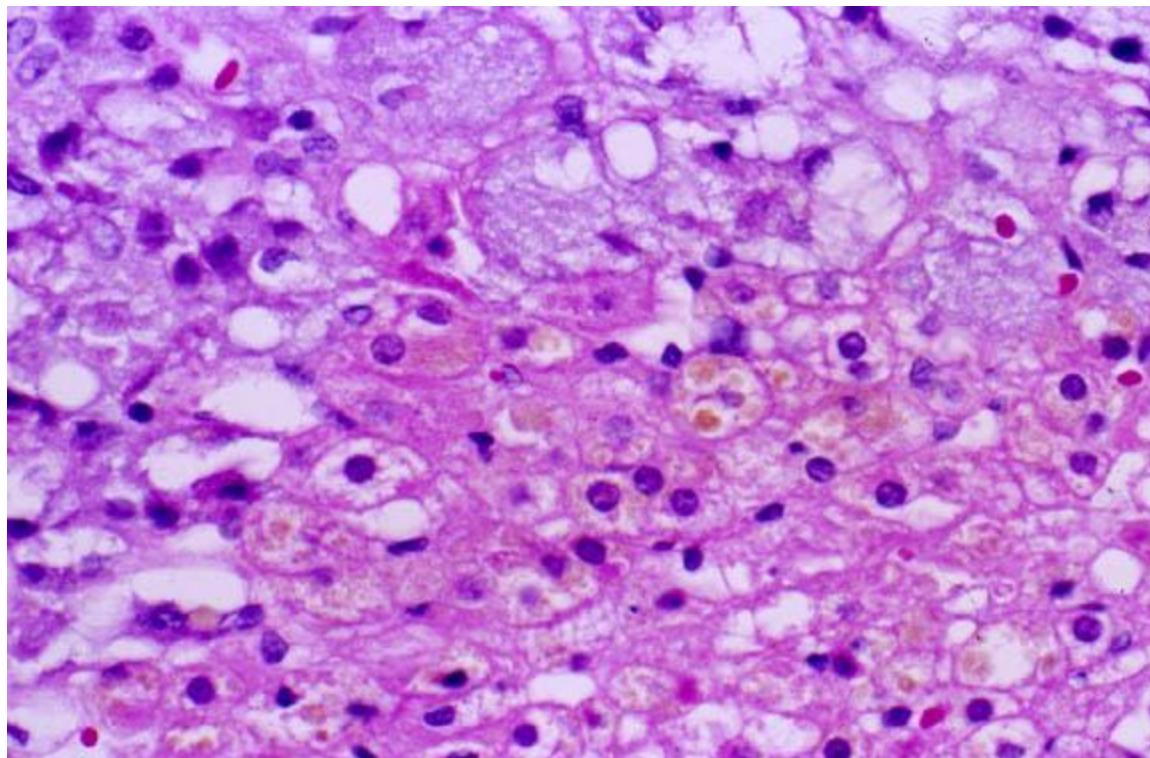

Adrenal medulla

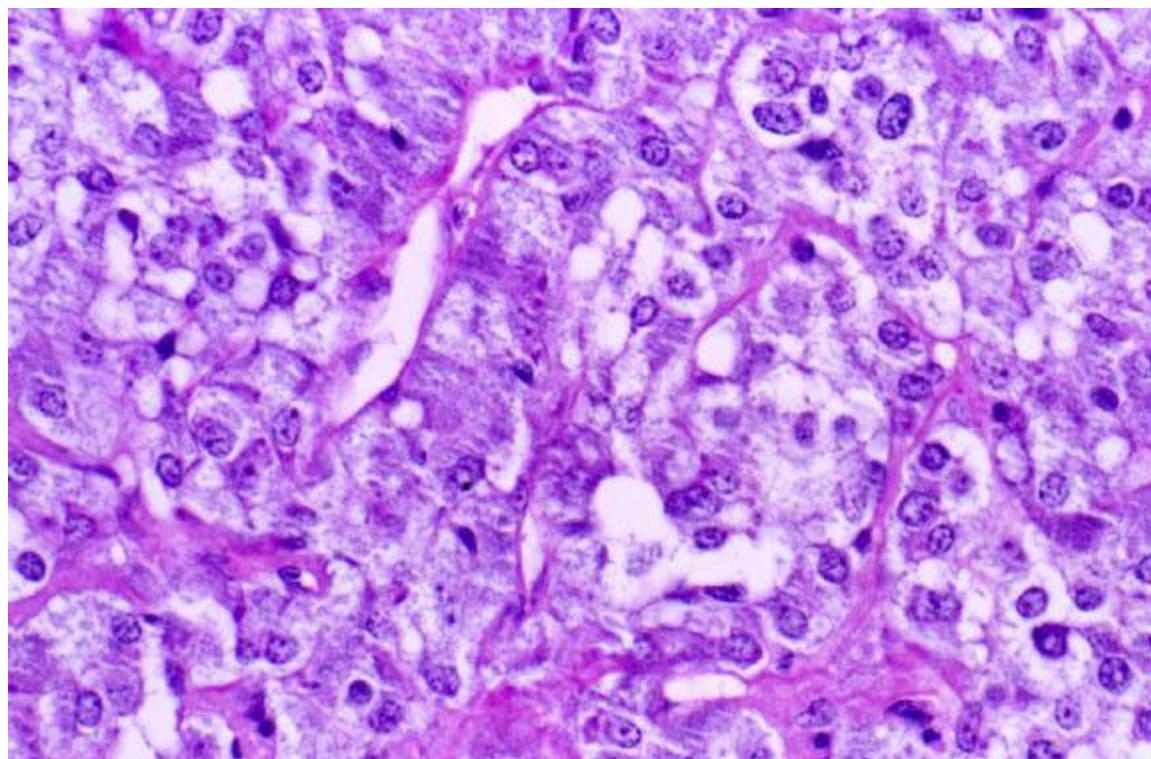

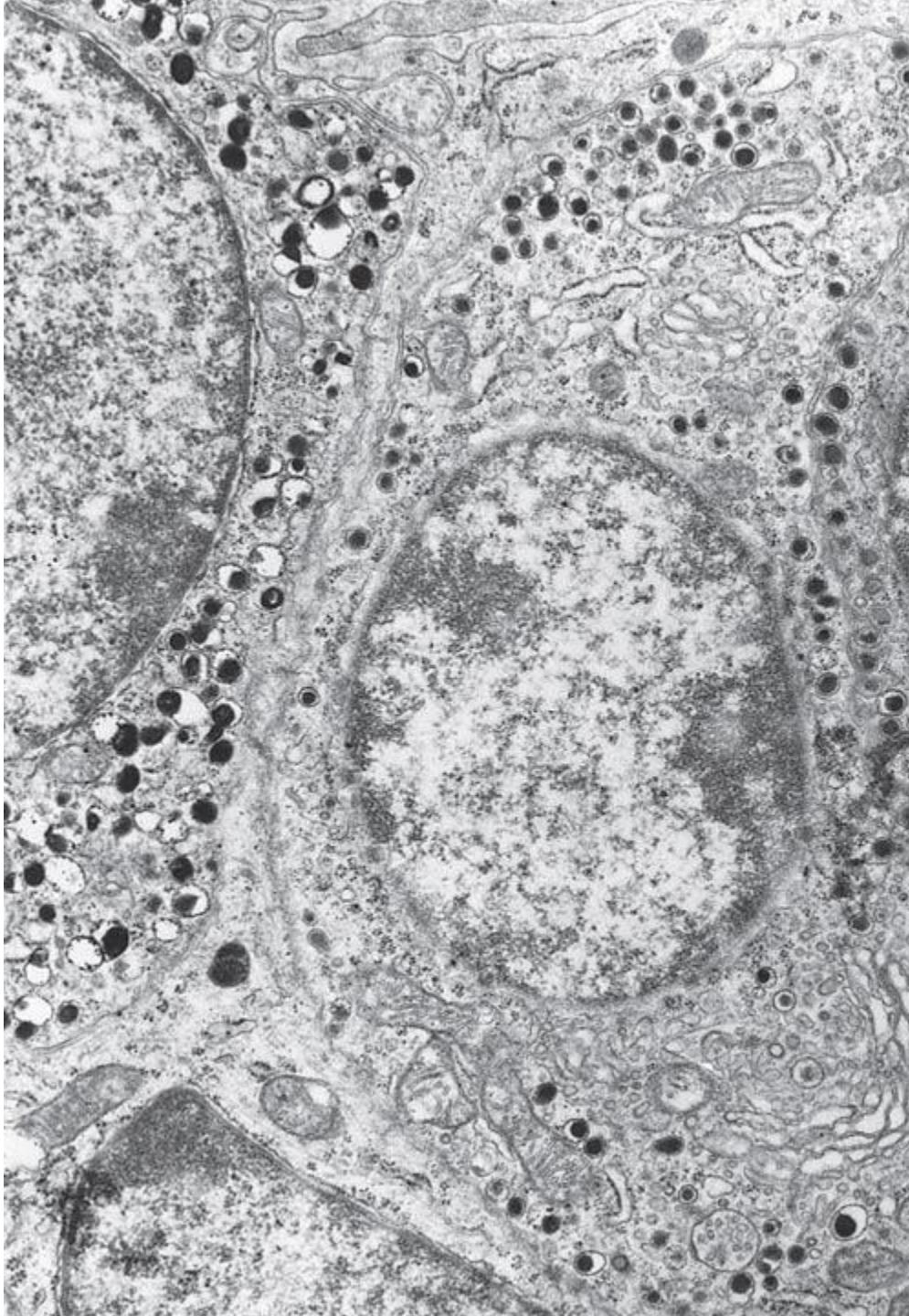

Thyroid gland

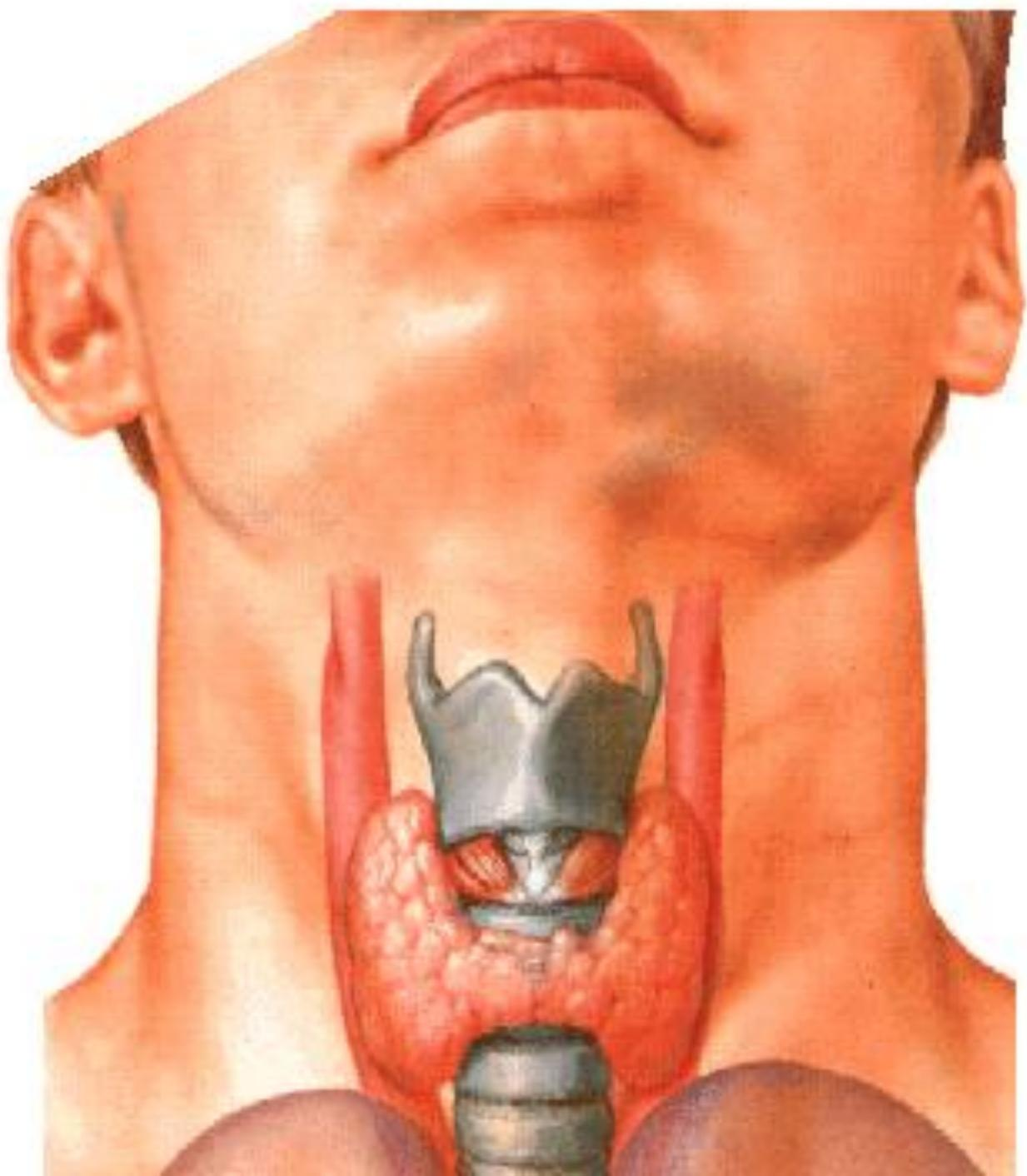

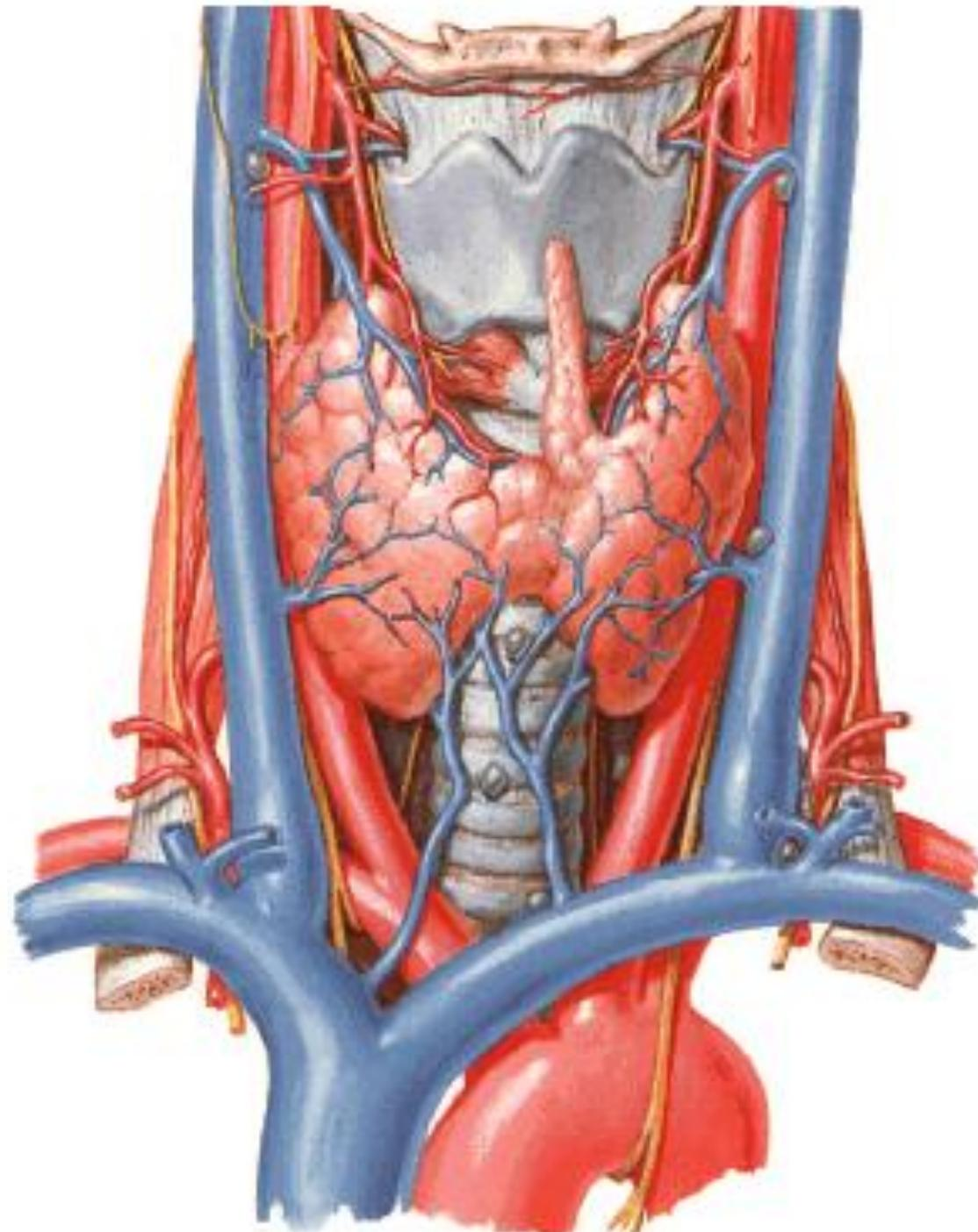

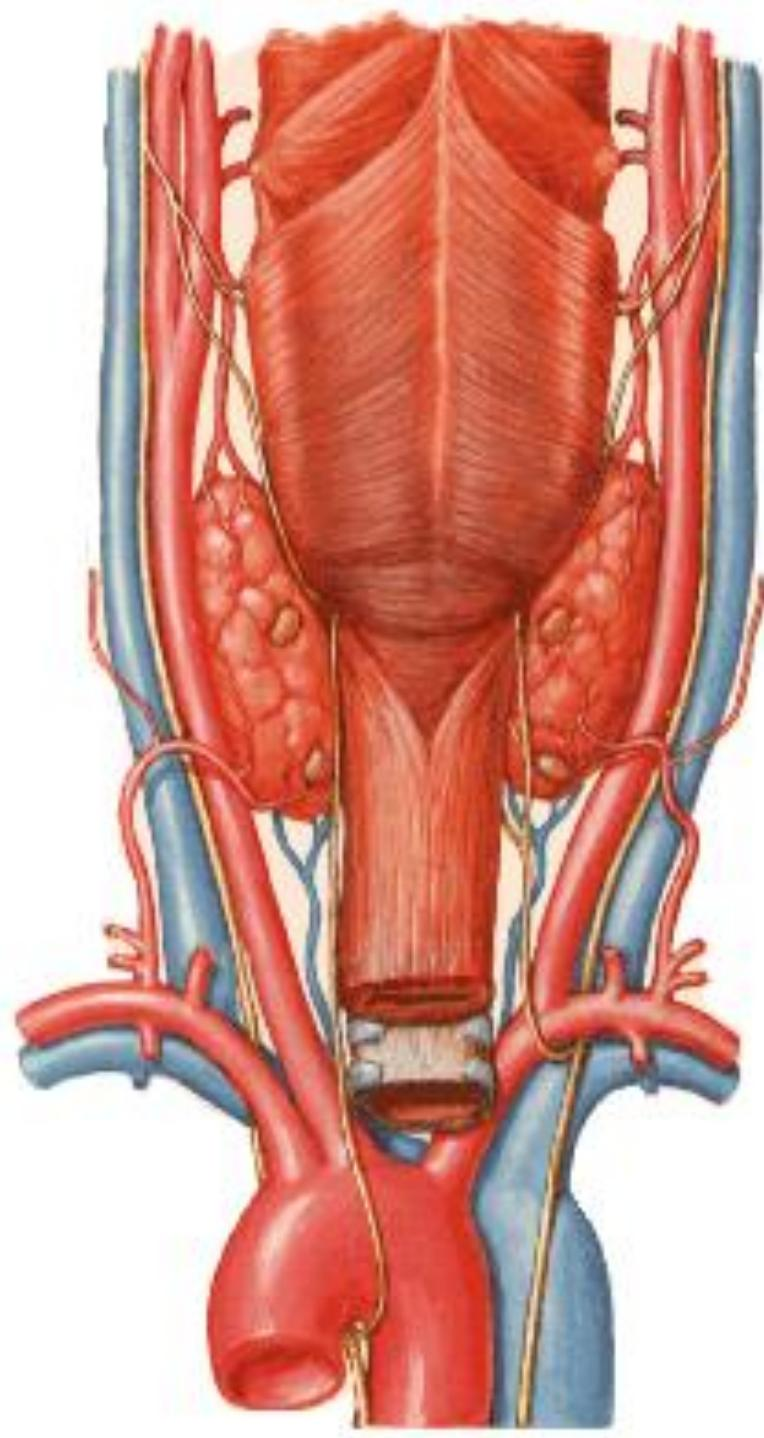

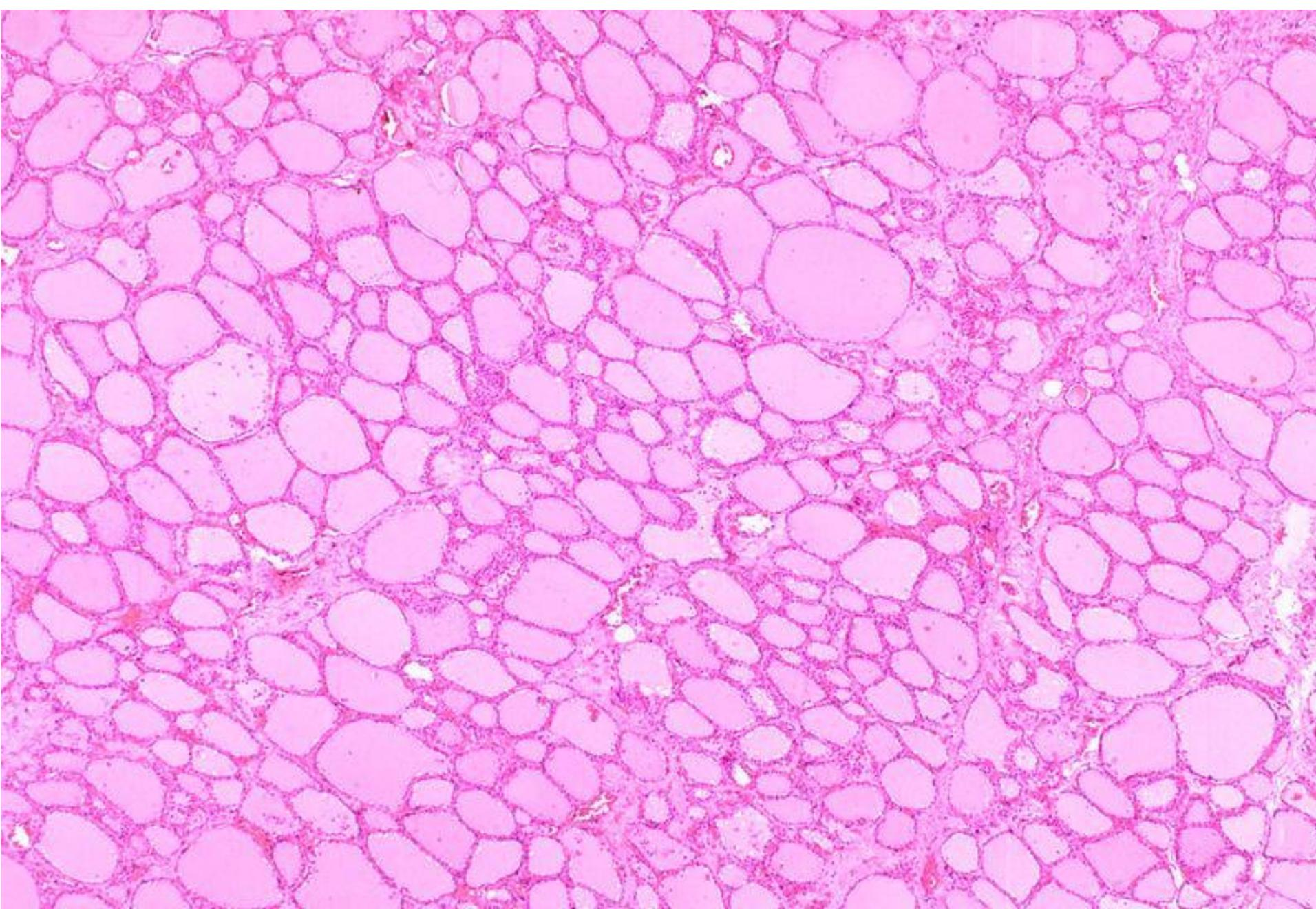

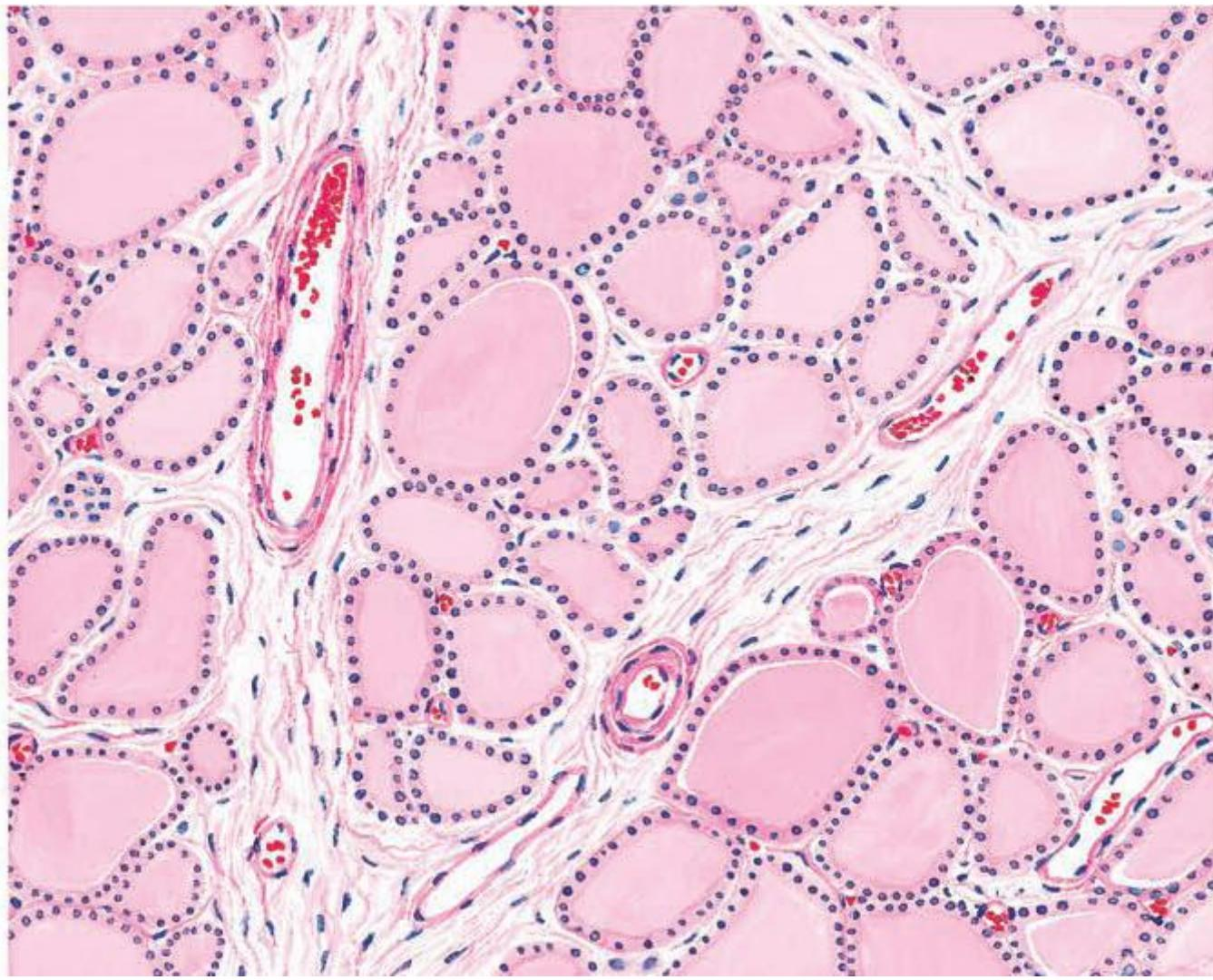

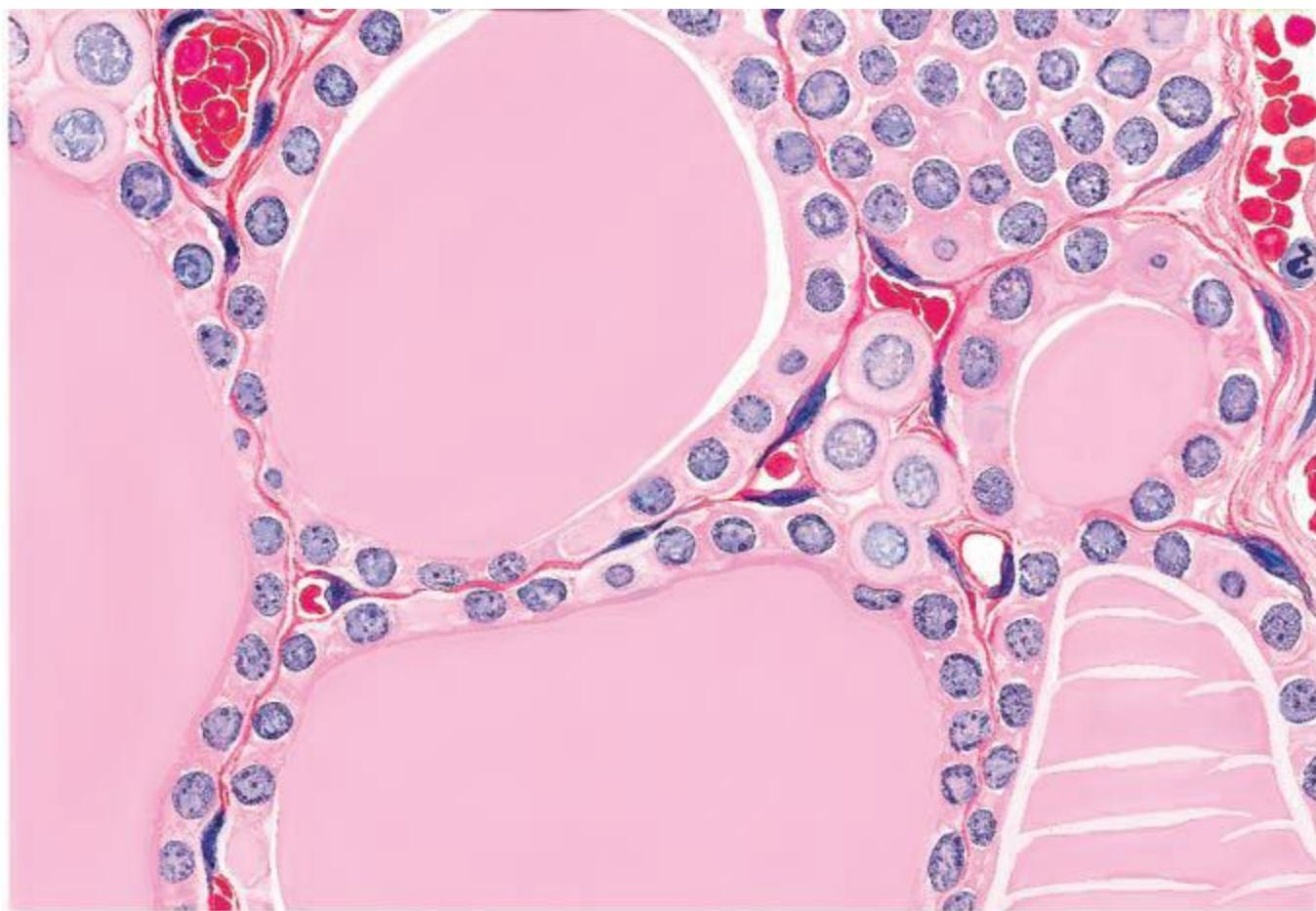

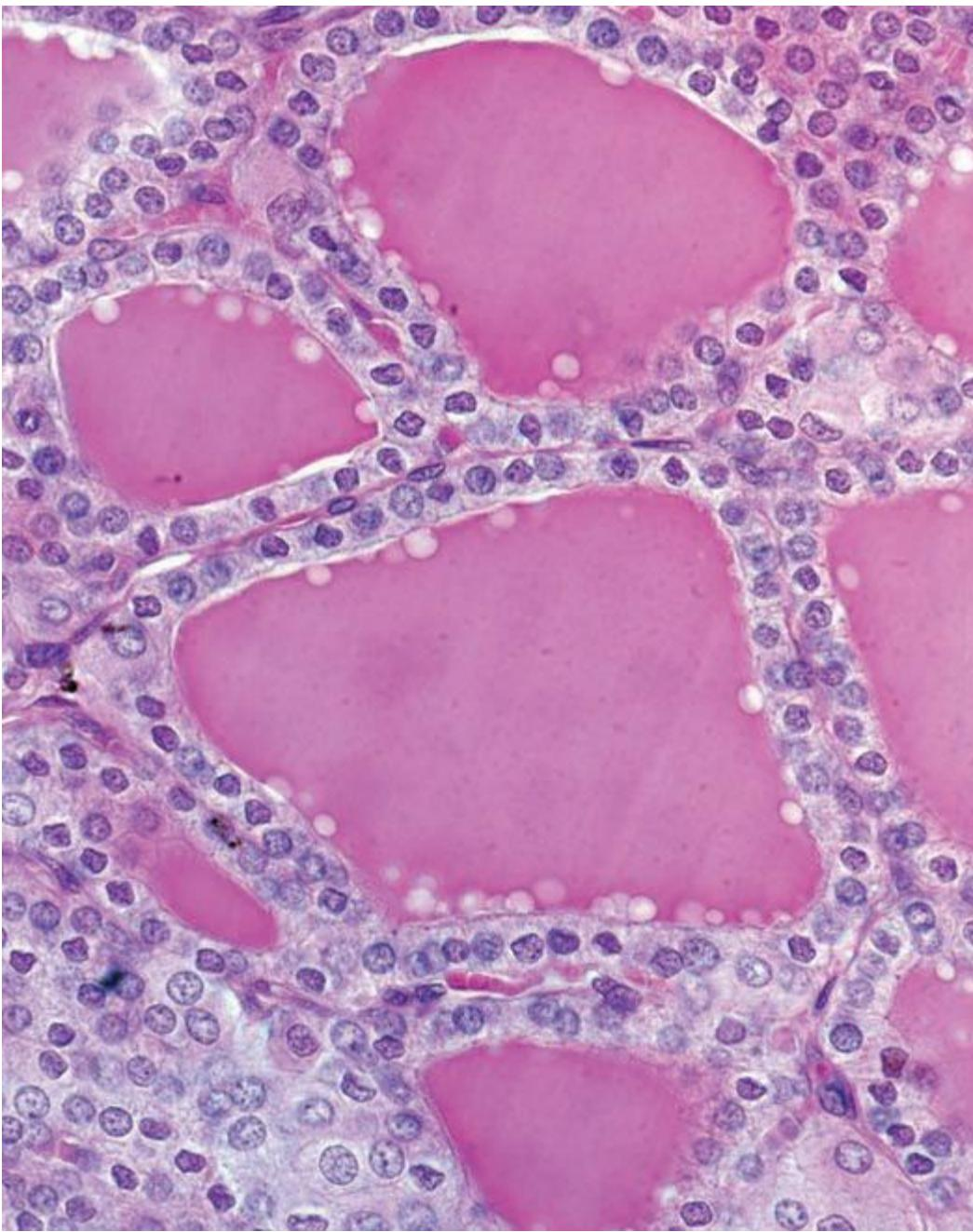

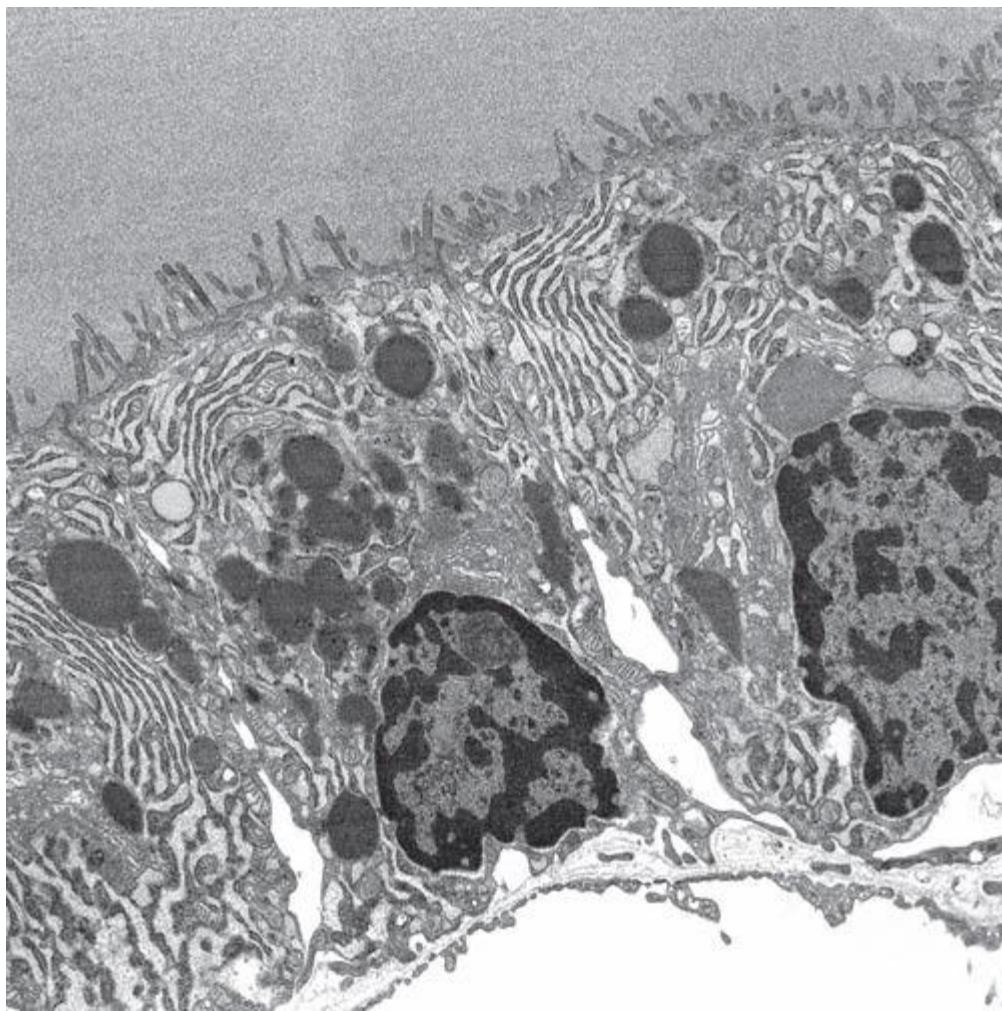

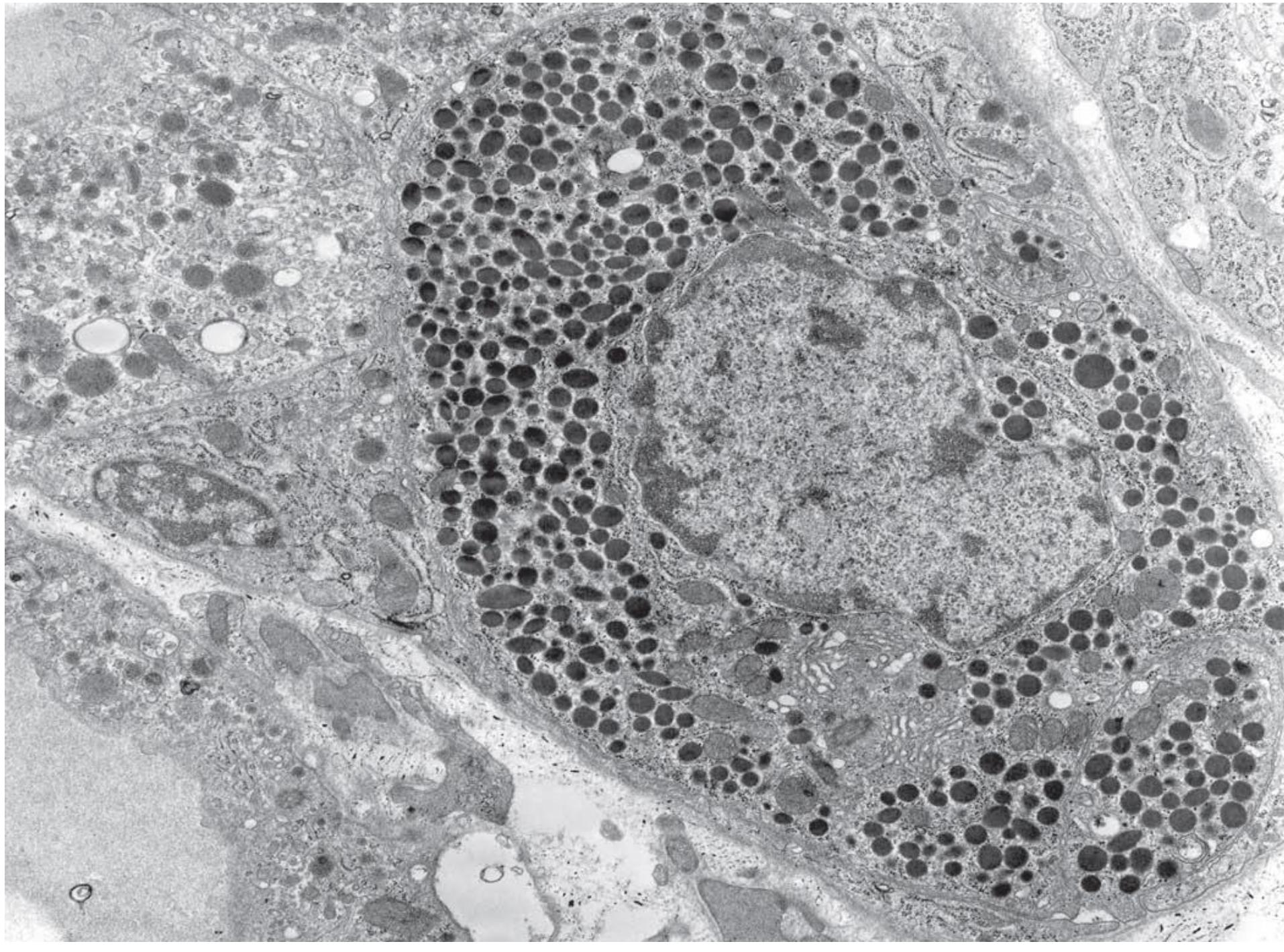

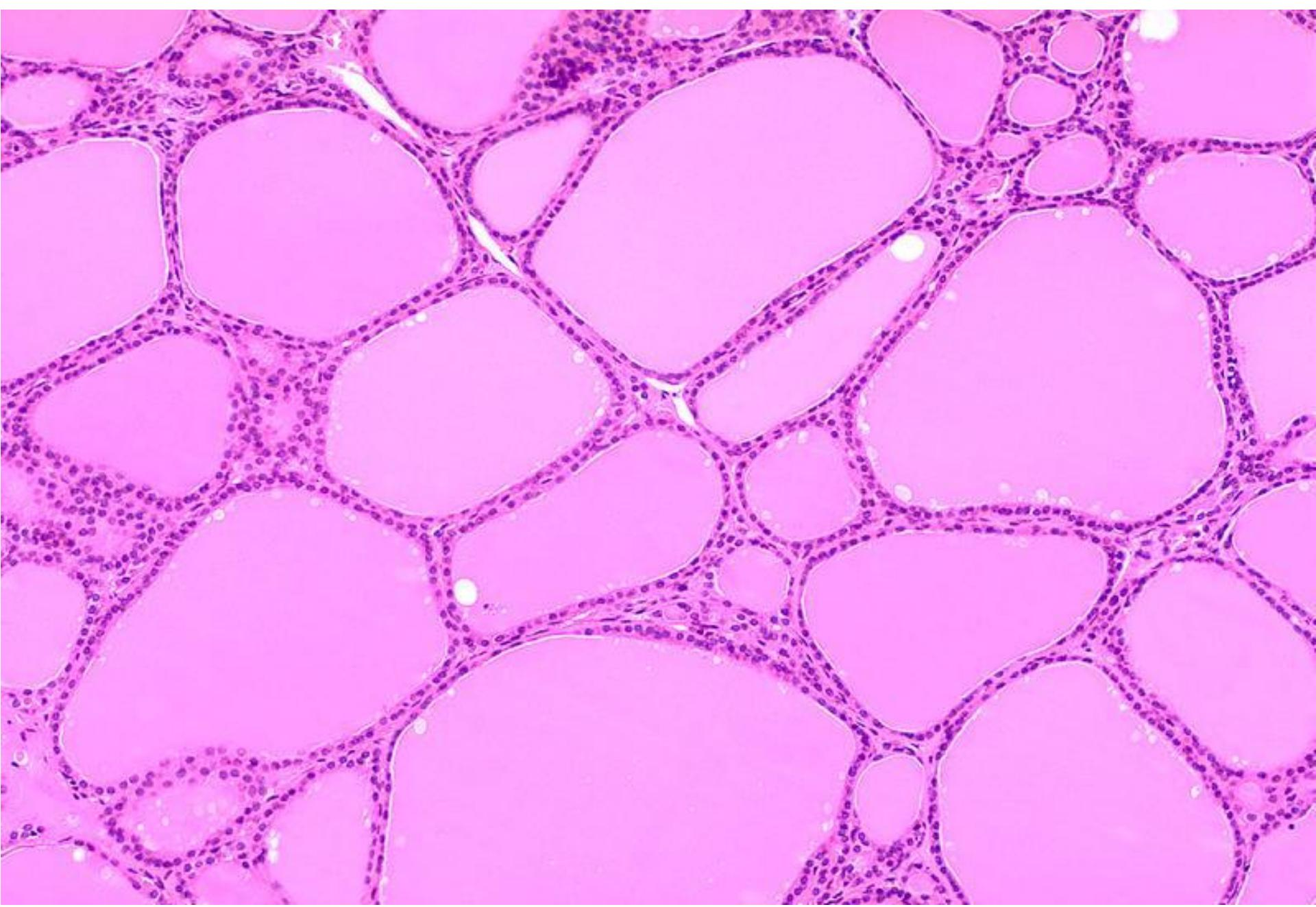

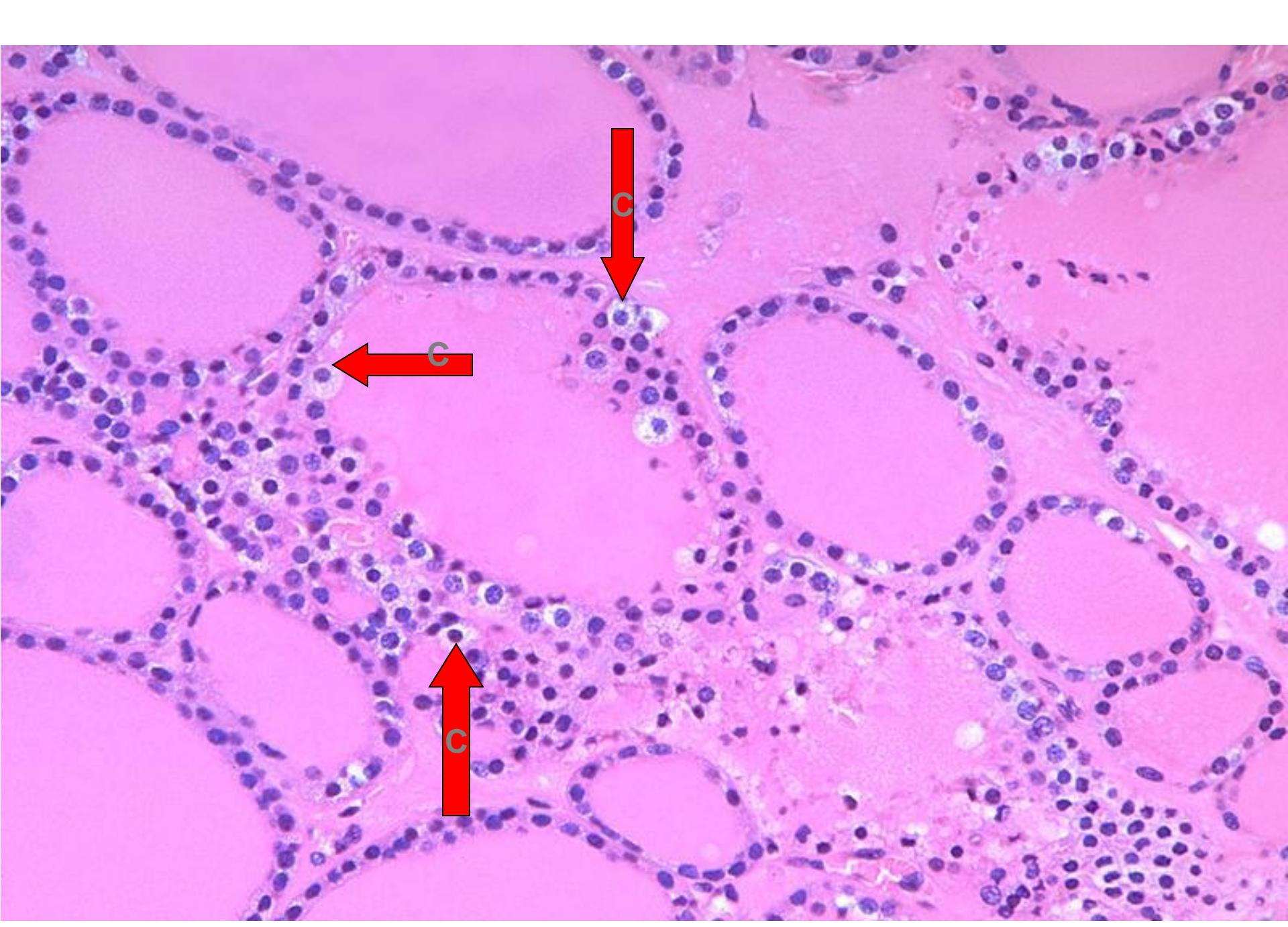

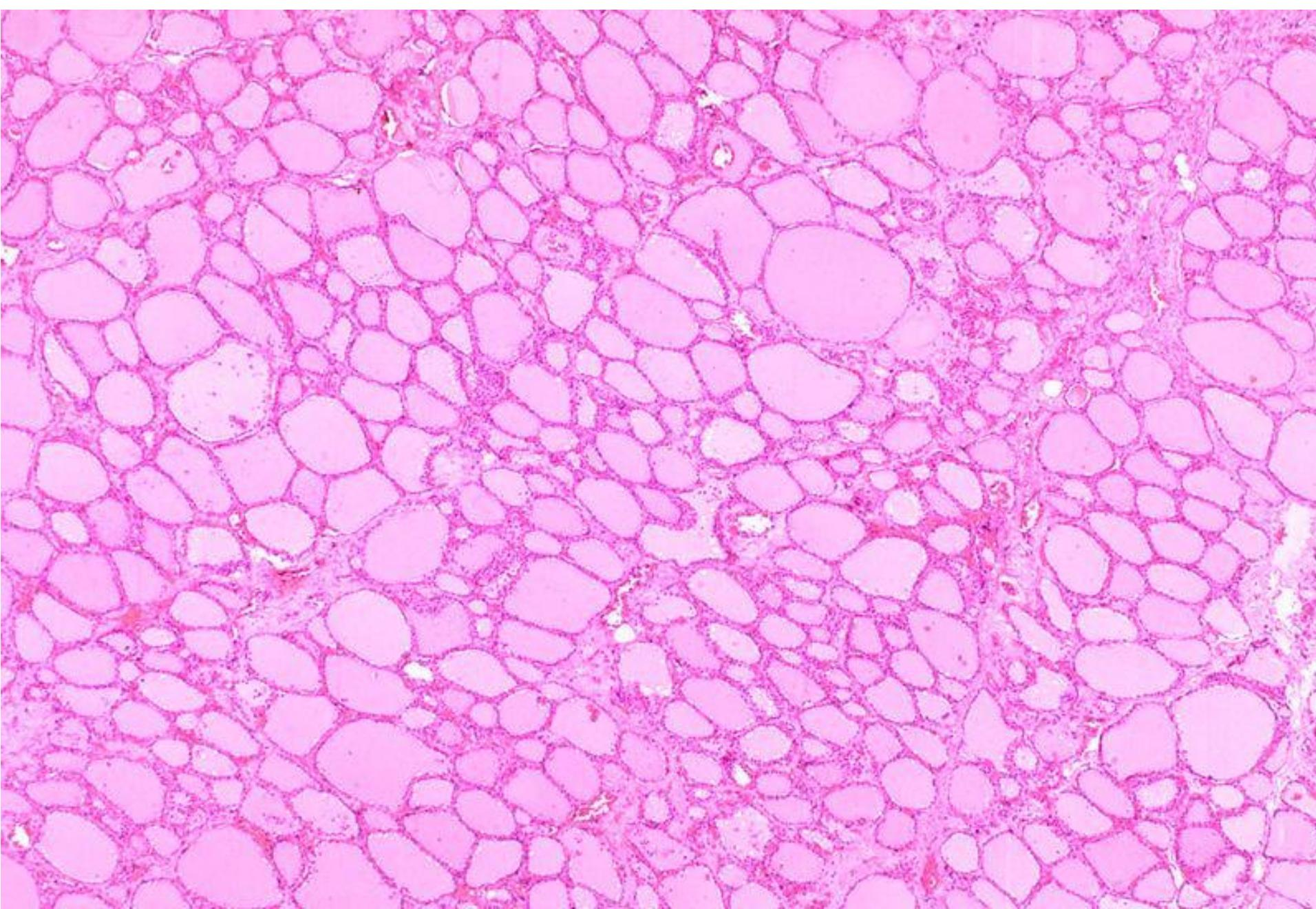

Thyroid





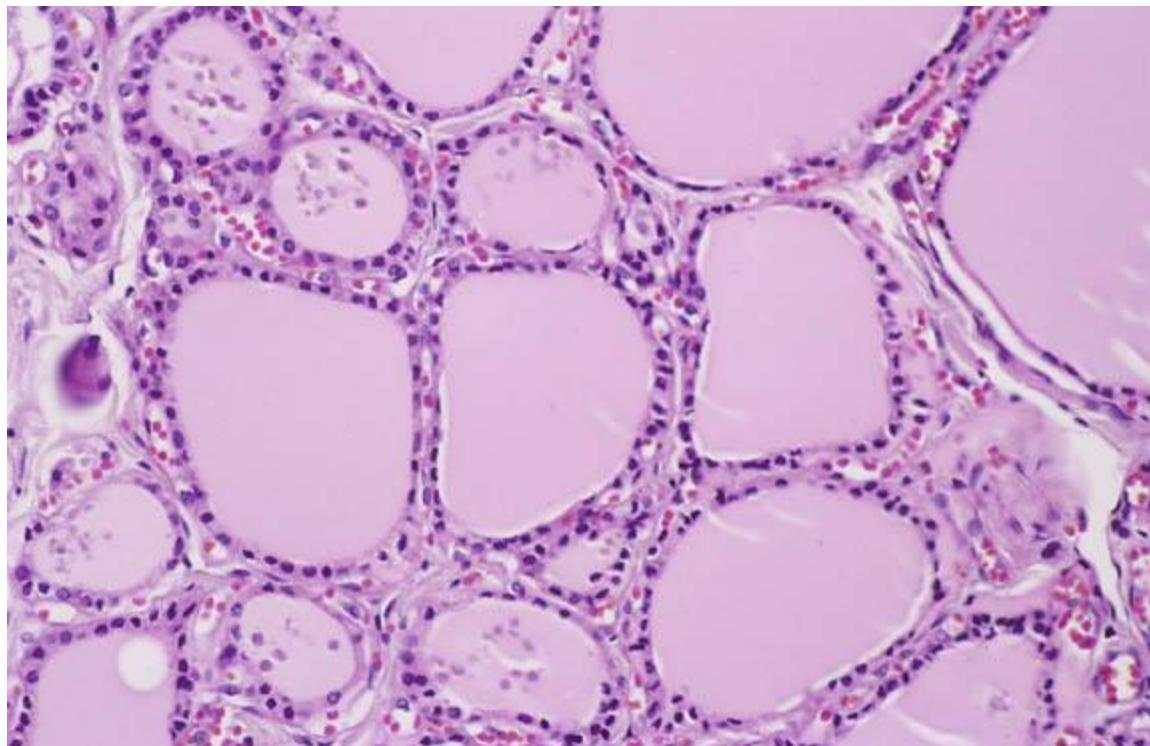

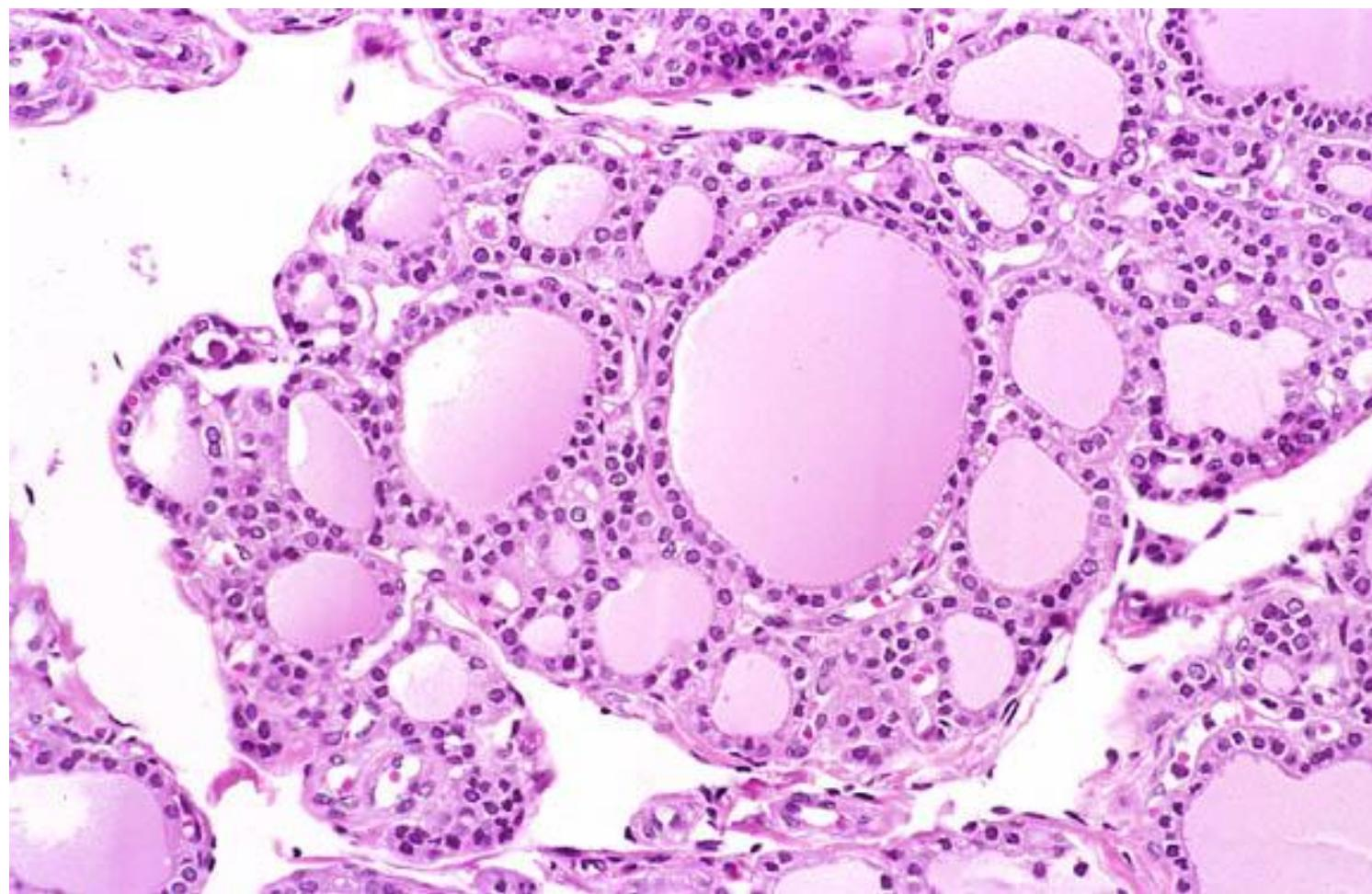

PARATHYROID GLAND

