Malignant tumors

Case 1:

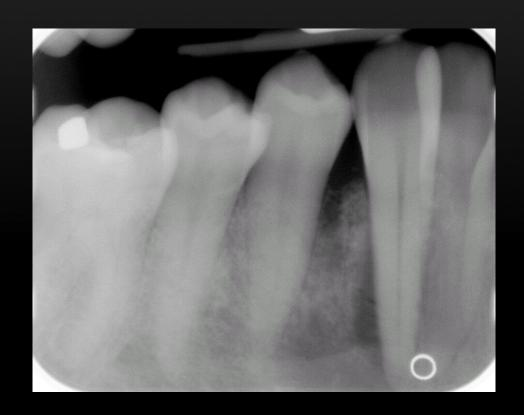

What are the radiographic signs of malignancy in this periapical radiograph. # Give your impression.

Case 2:

- # 31 year old male was referred to Oral Surgery for evaluation and management of a lesion of left mandible.
- # What are the pertinent findings and give your impression.

Case 2:

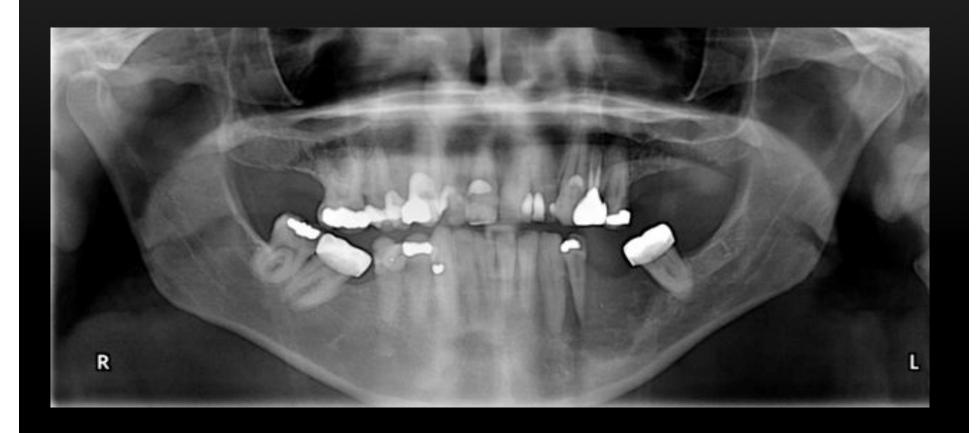

Case 3:

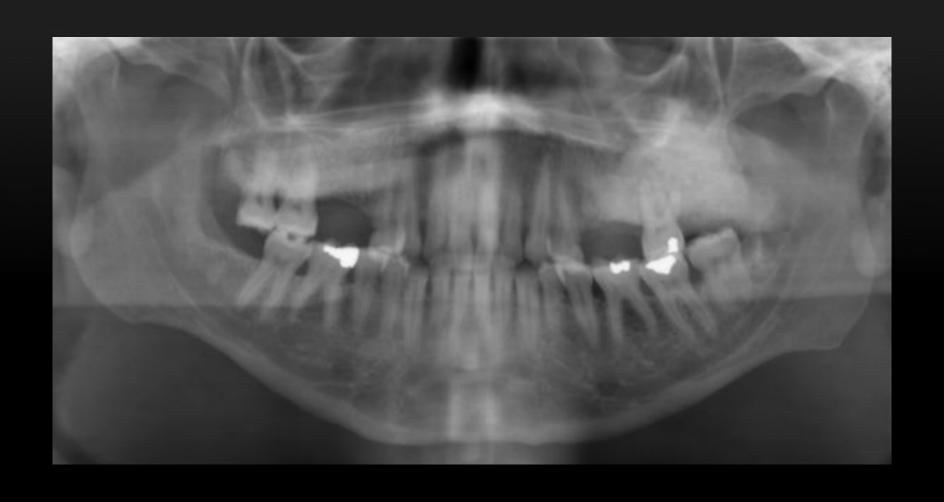

Describe the radiographic appearance of the lesion. # What categories can be considered for this case?

Case 4:

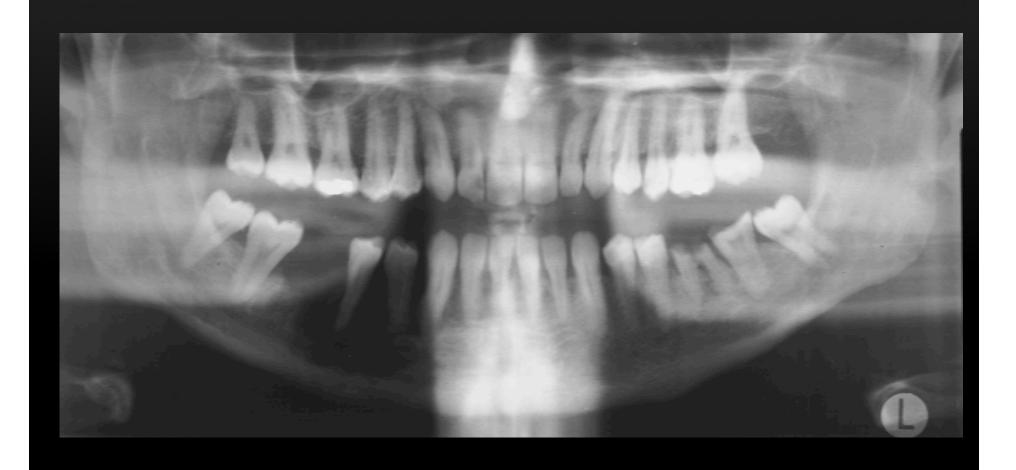

Describe the radiographic findings of interest in this panoramic image. # What is your impression?

Case 5:

- # 61 year old male patient presented with a complaint of a dull ache and swelling in his left maxillary premolar region for past four weeks.
- # What are your radiographic findings and impression?

Case 5:

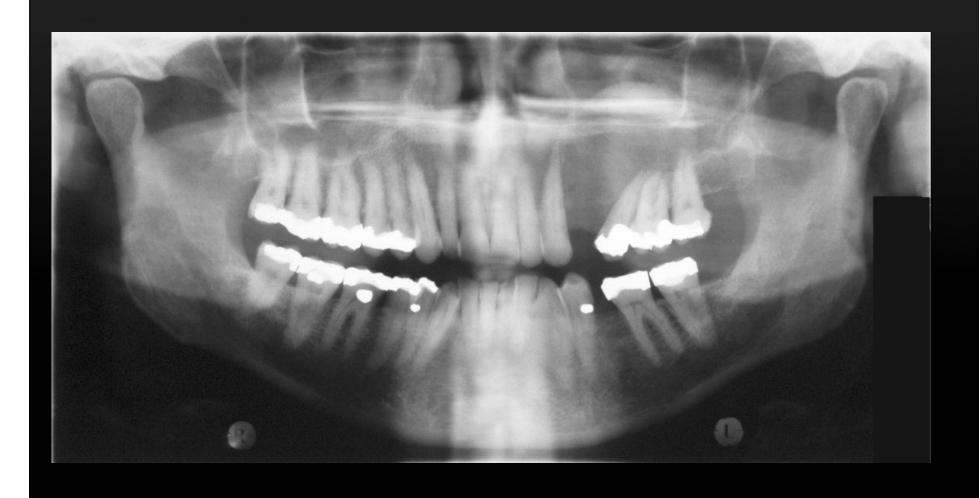

Case 6:

- * A 68 year old female patient presented with pain and numbness of the right side of her face for three or four weeks. The pain and numbness remained after a course of antibiotics.
- # What are the radiographic findings and give your impression.

Case 6:

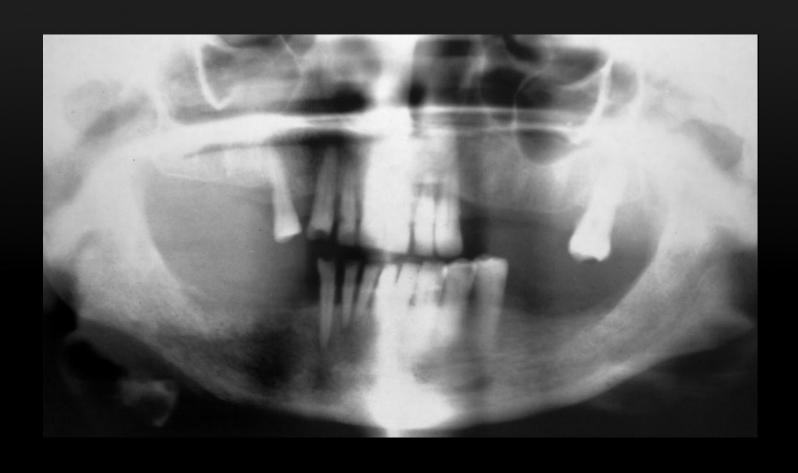

Case 7:

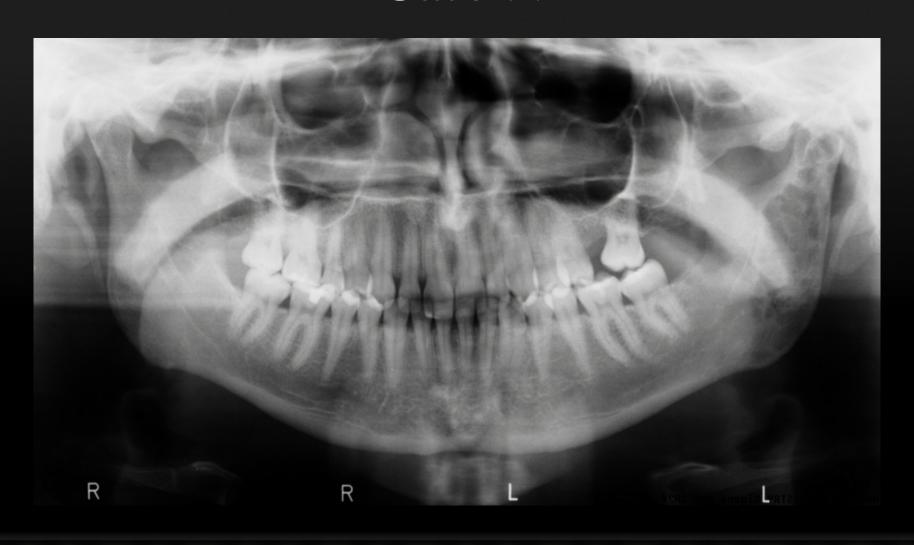

What are the radiographic findings in this panoramic image? # Give your differential for this case.

Case 8:

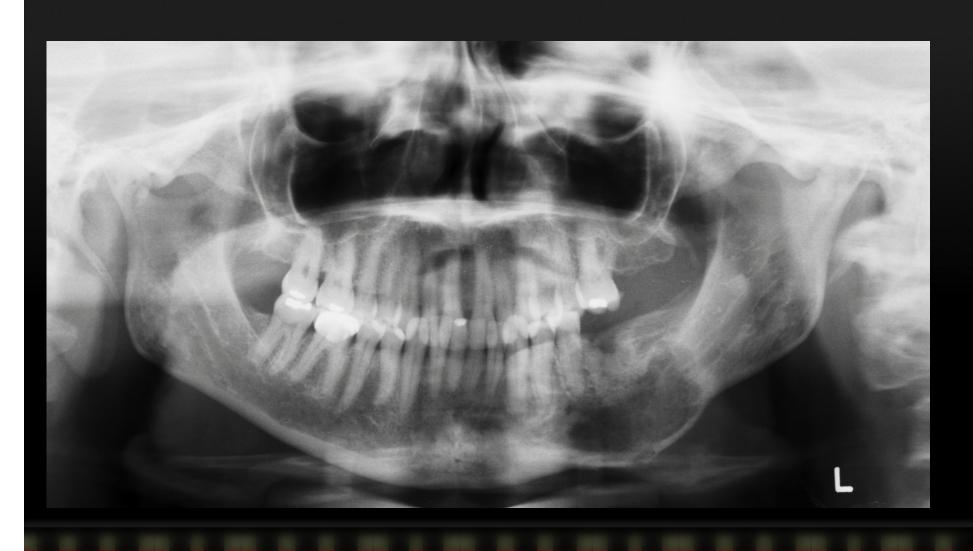

What are the radiographic signs consistent with a lesion in this panoramic radiograph. # What is your impression?

Case 9:

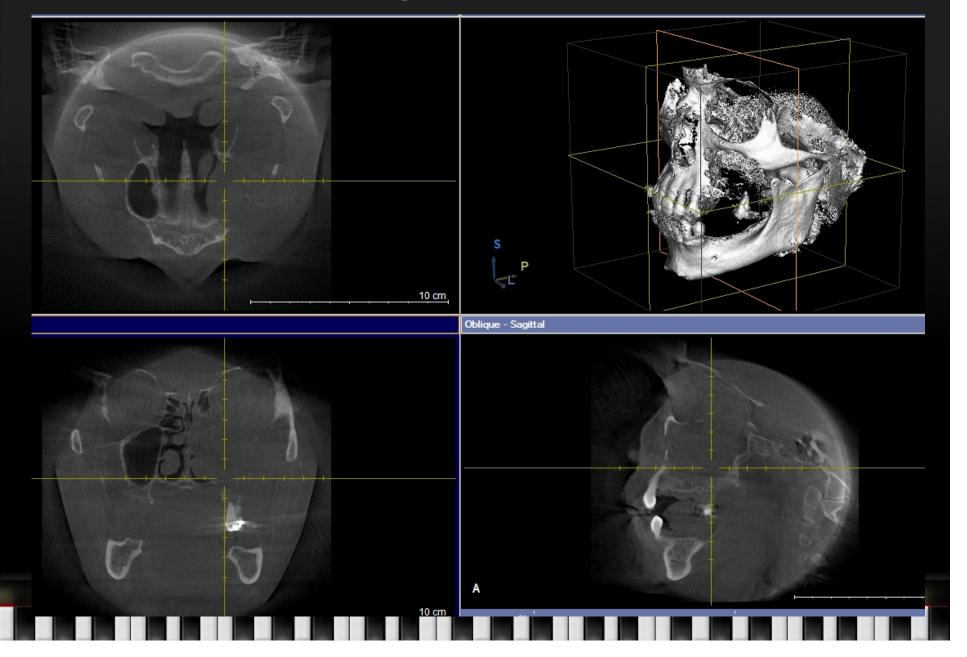

Identify the radiographic modality. # Describe the radiographic findings and give your differential.

Case 10:

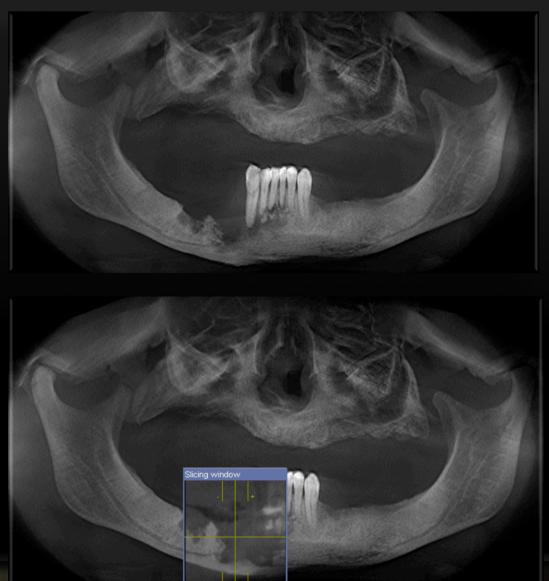

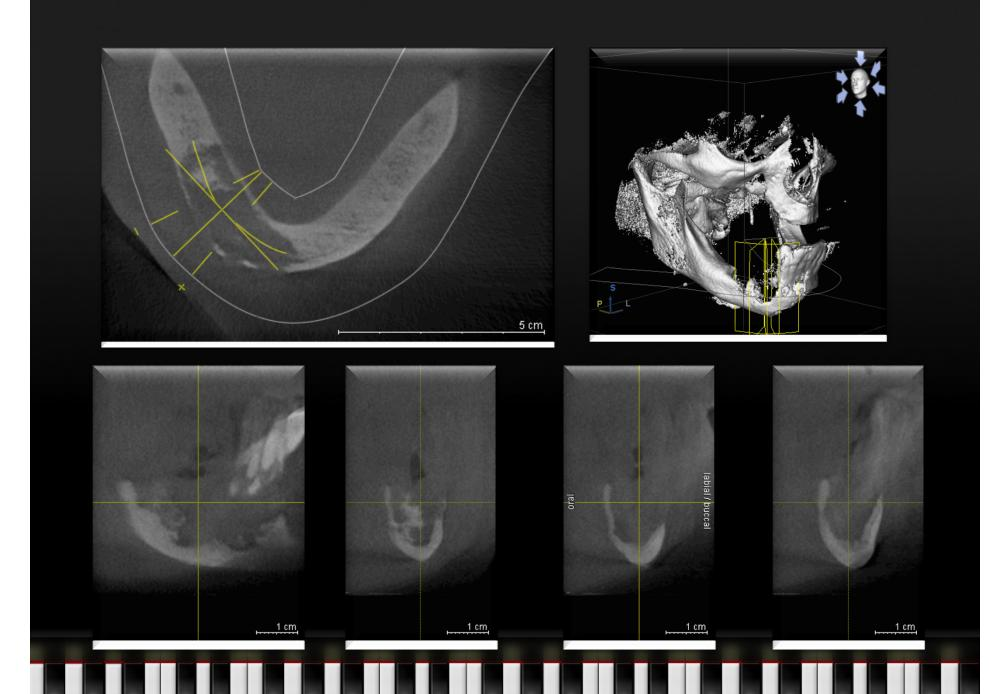

Identify the radiographic modality. What are the radiographic signs of interest in these images. Give your impression.

Thanks ©