Tongue and Salivary Glands

The Tongue

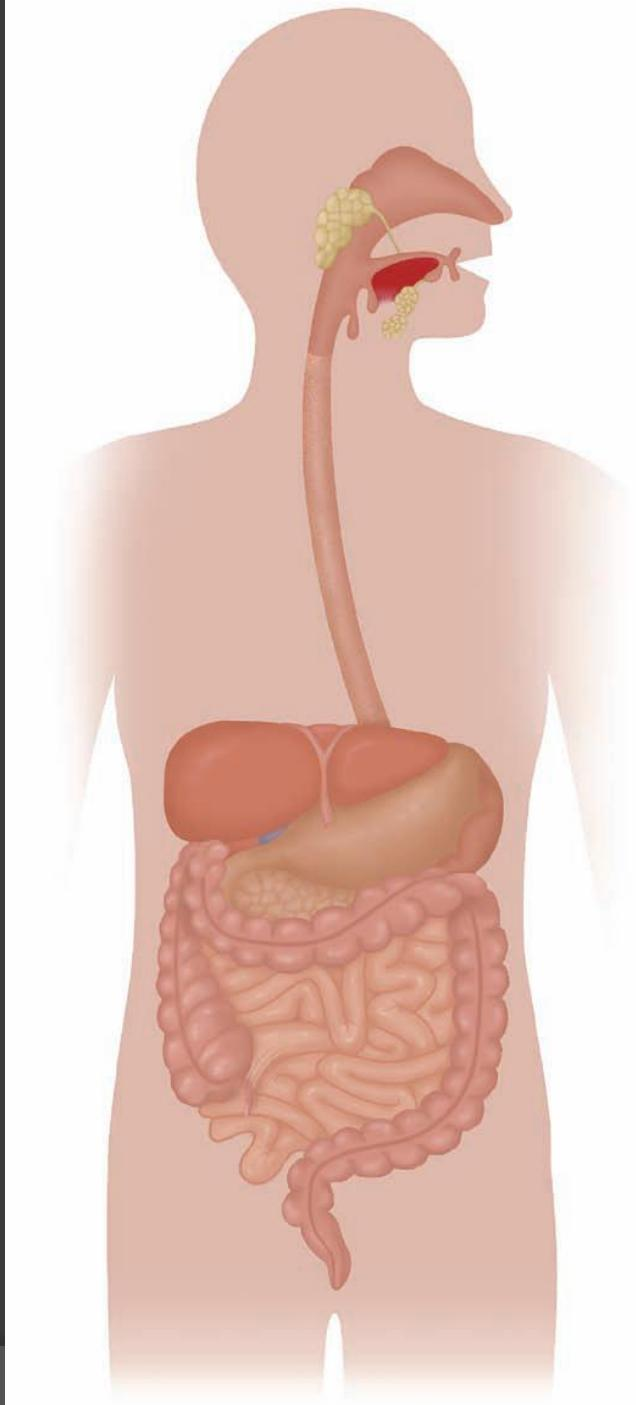

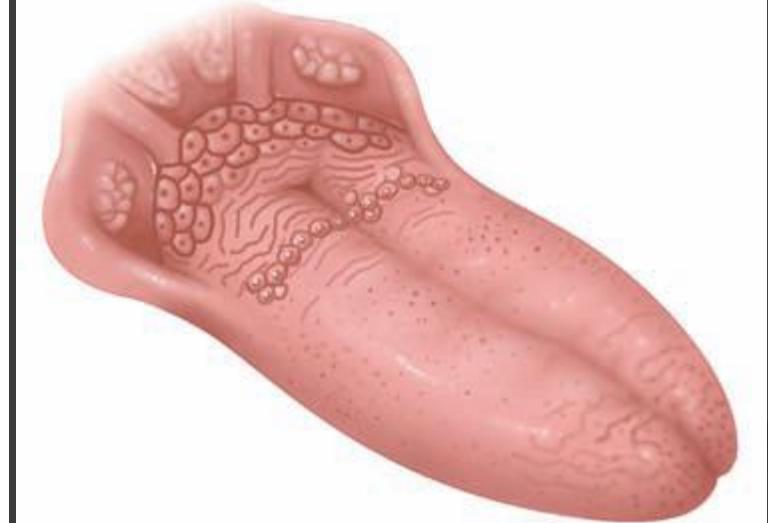

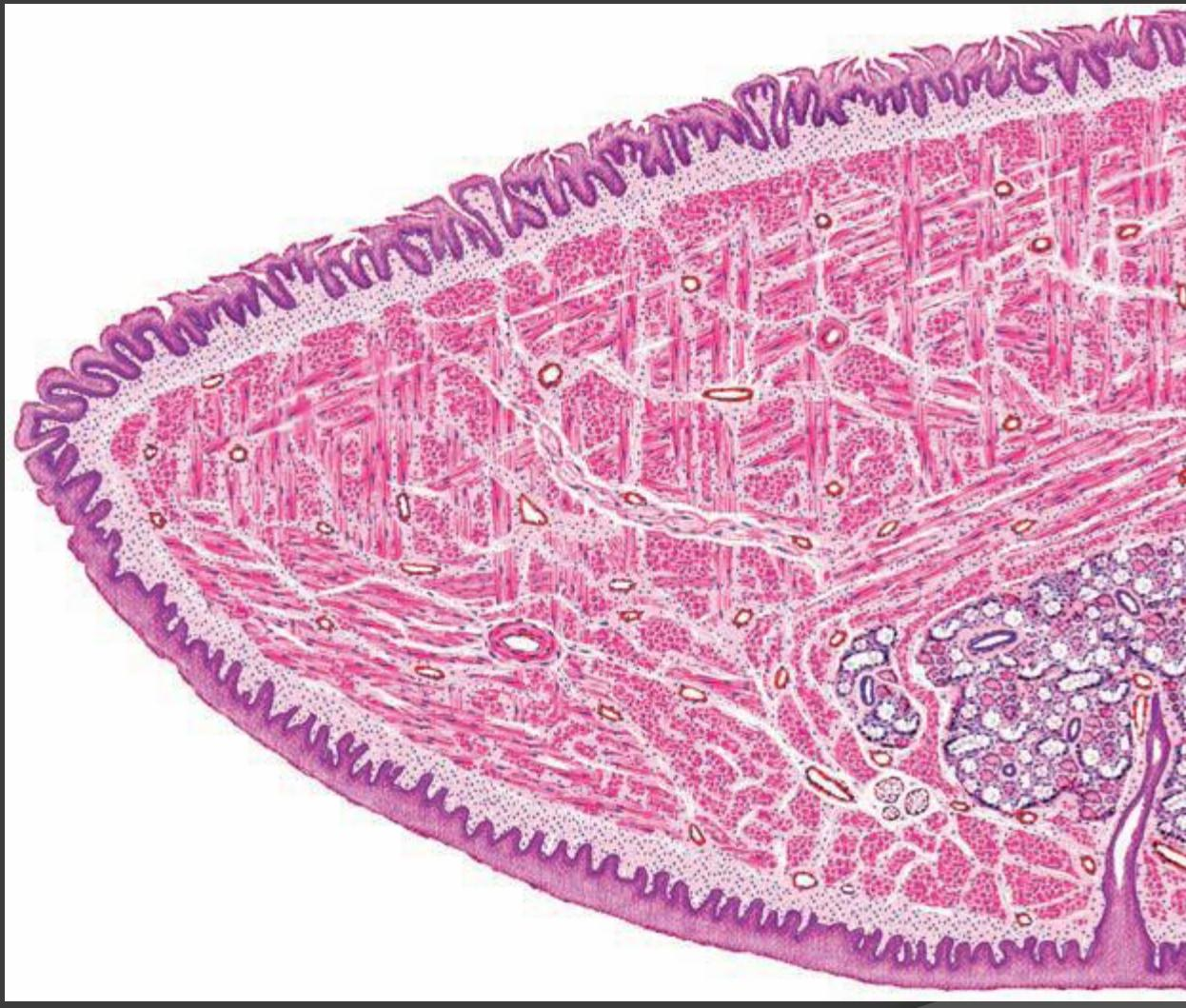

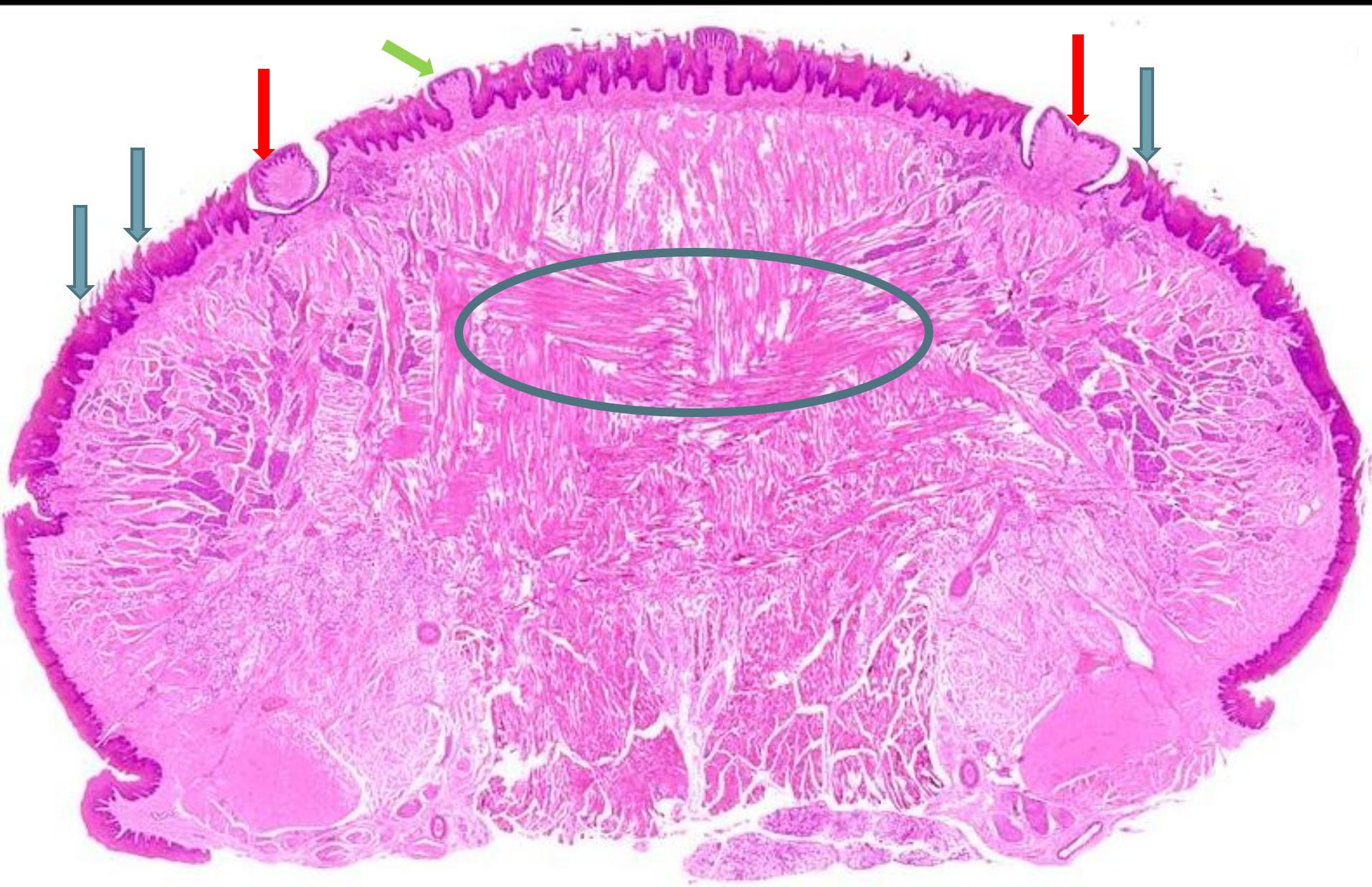

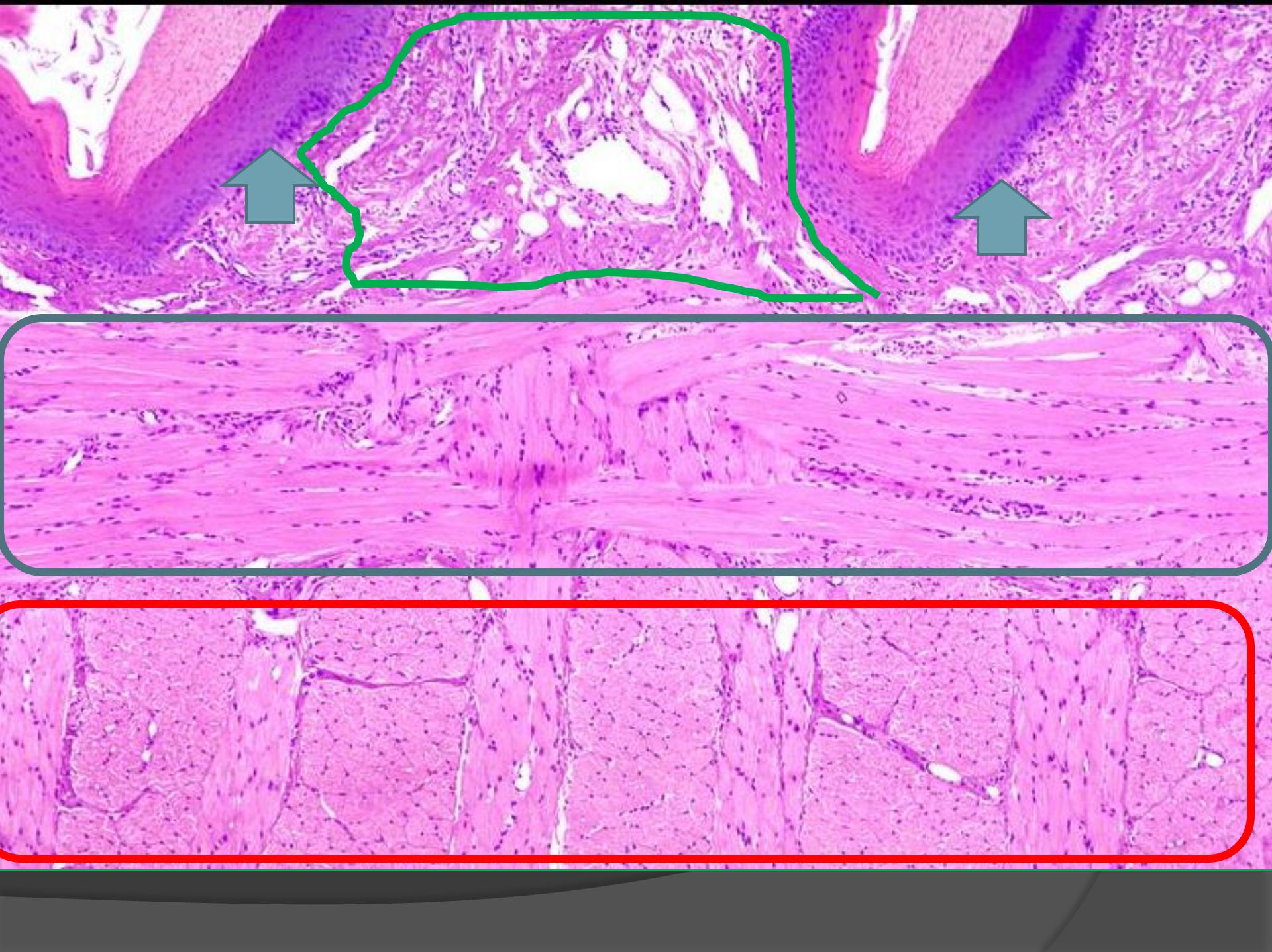

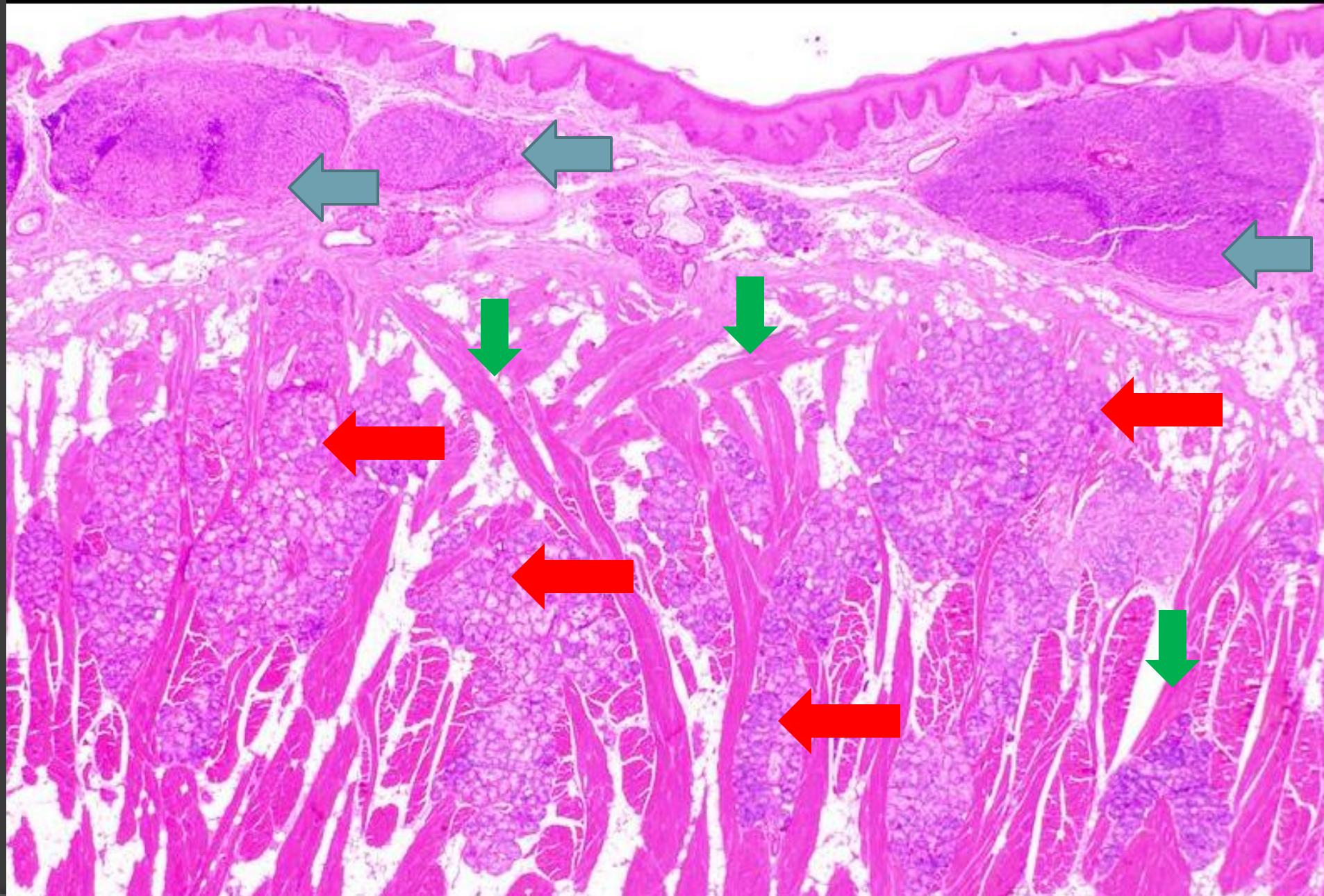

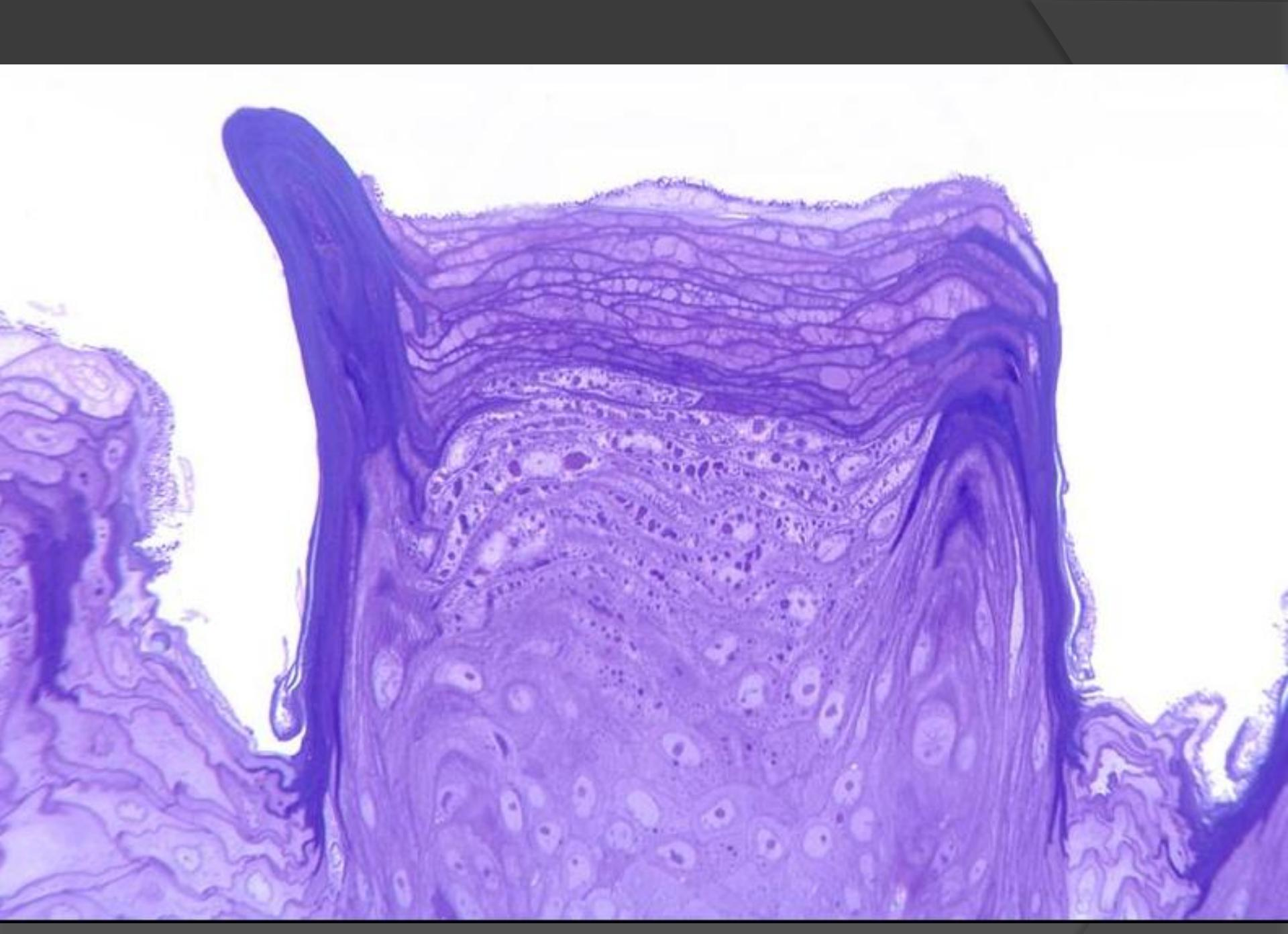

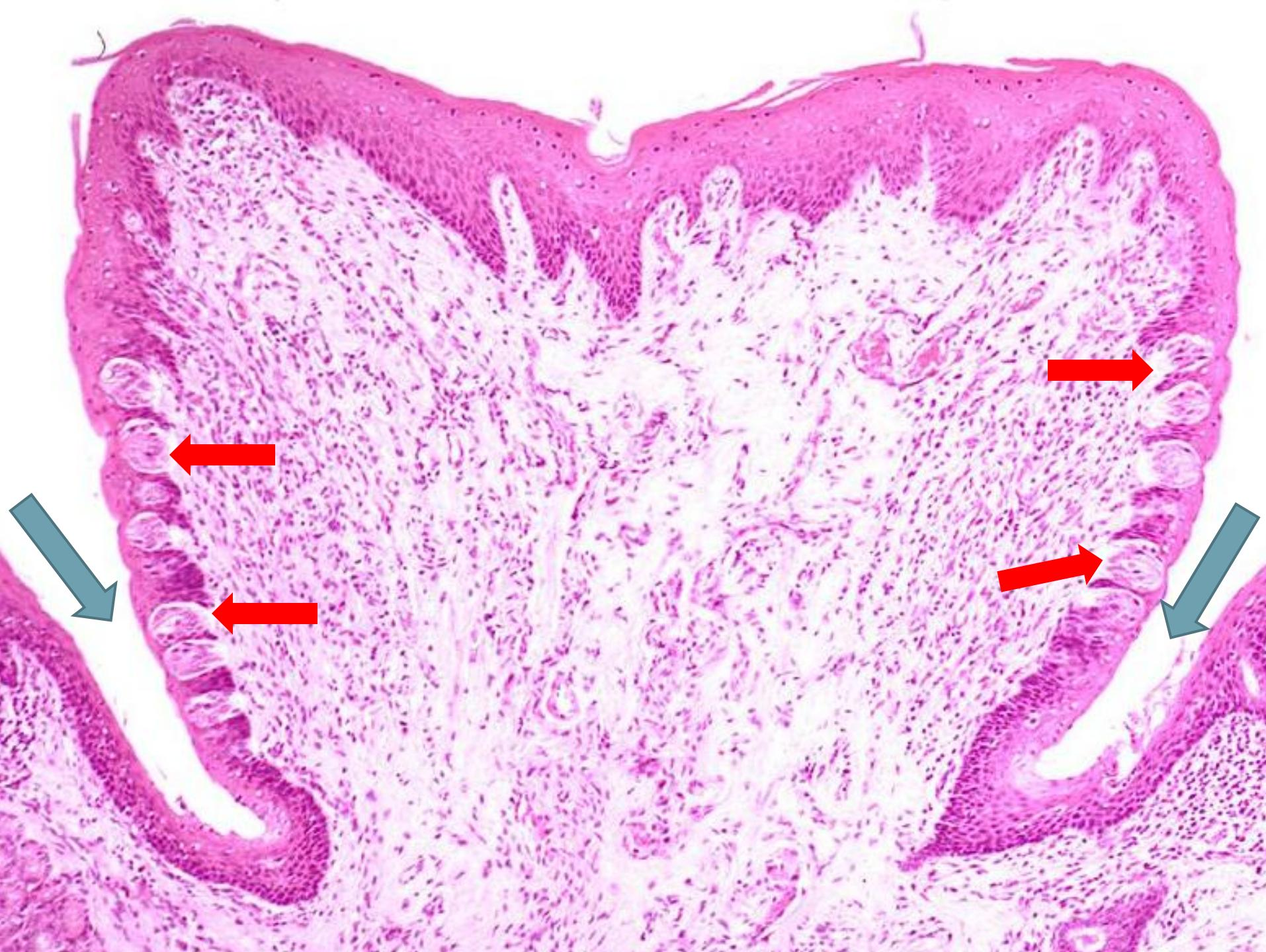

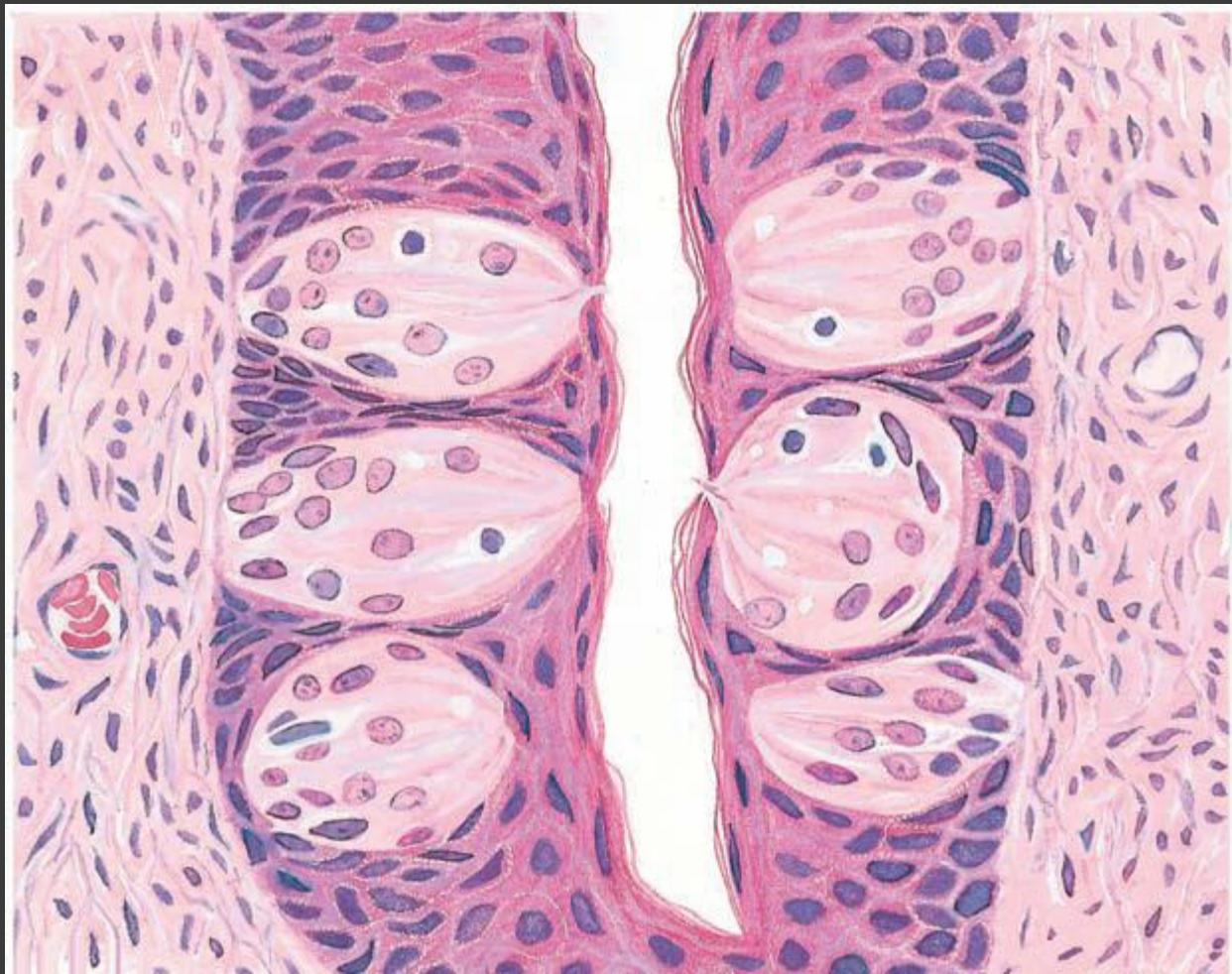

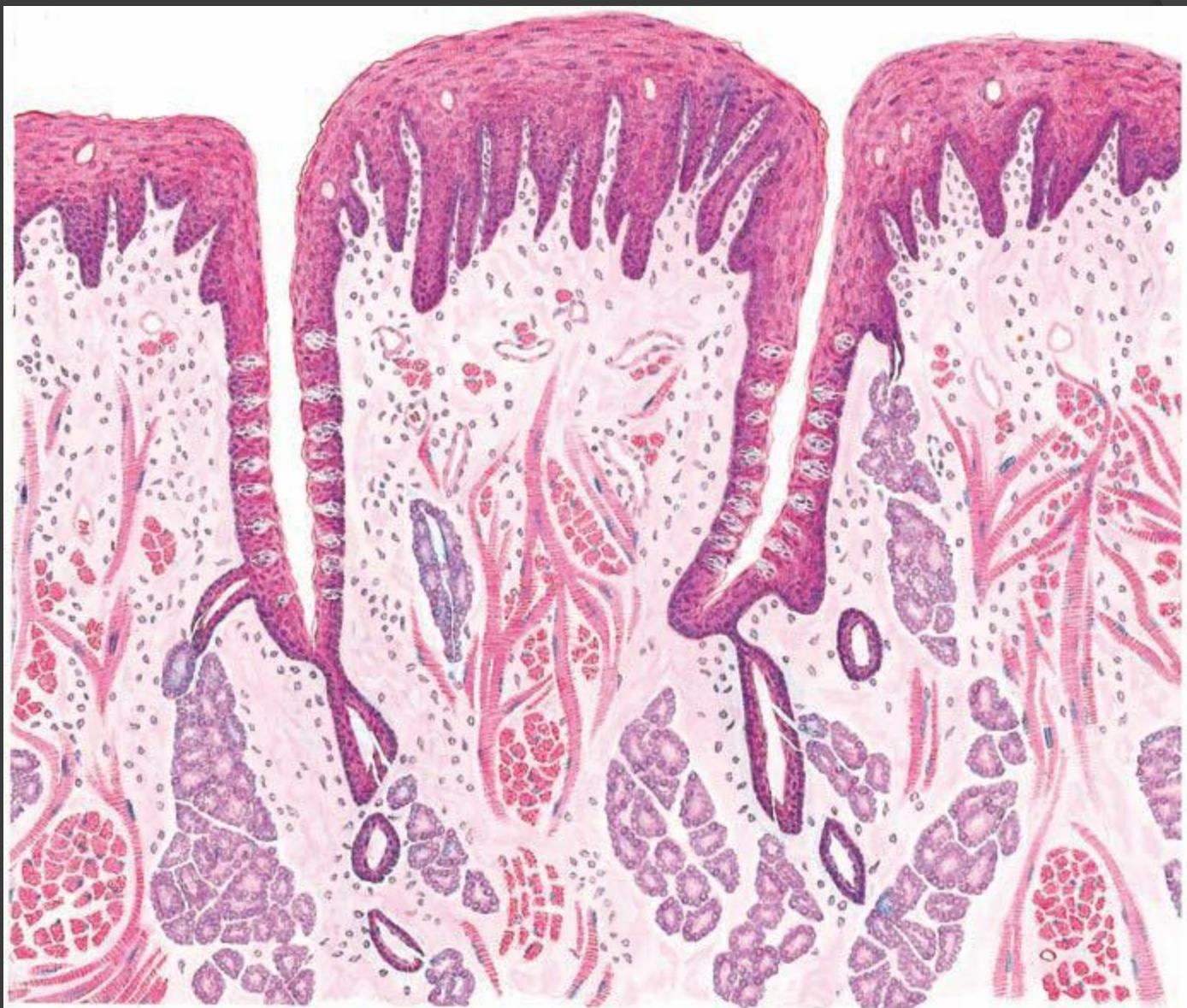

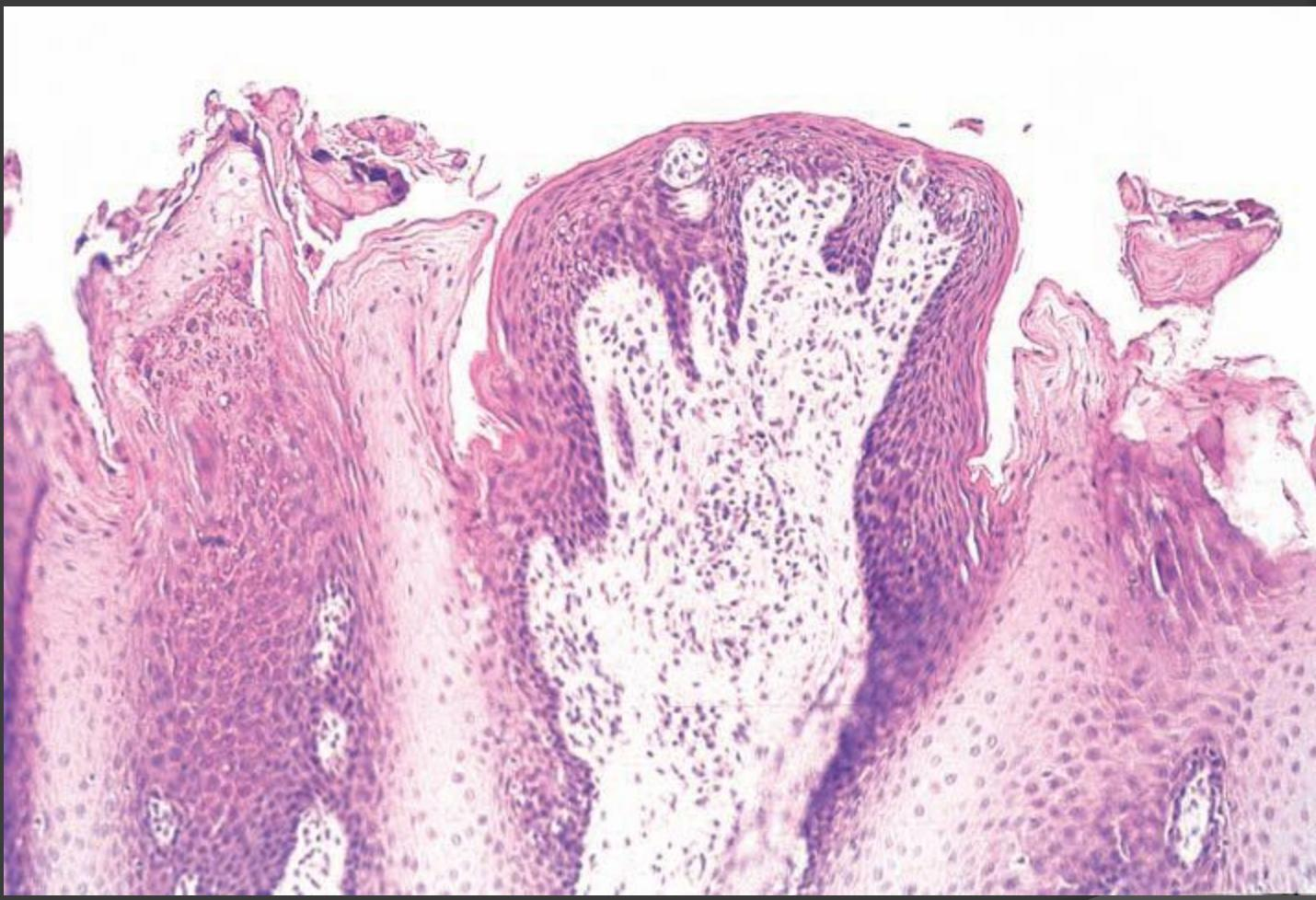

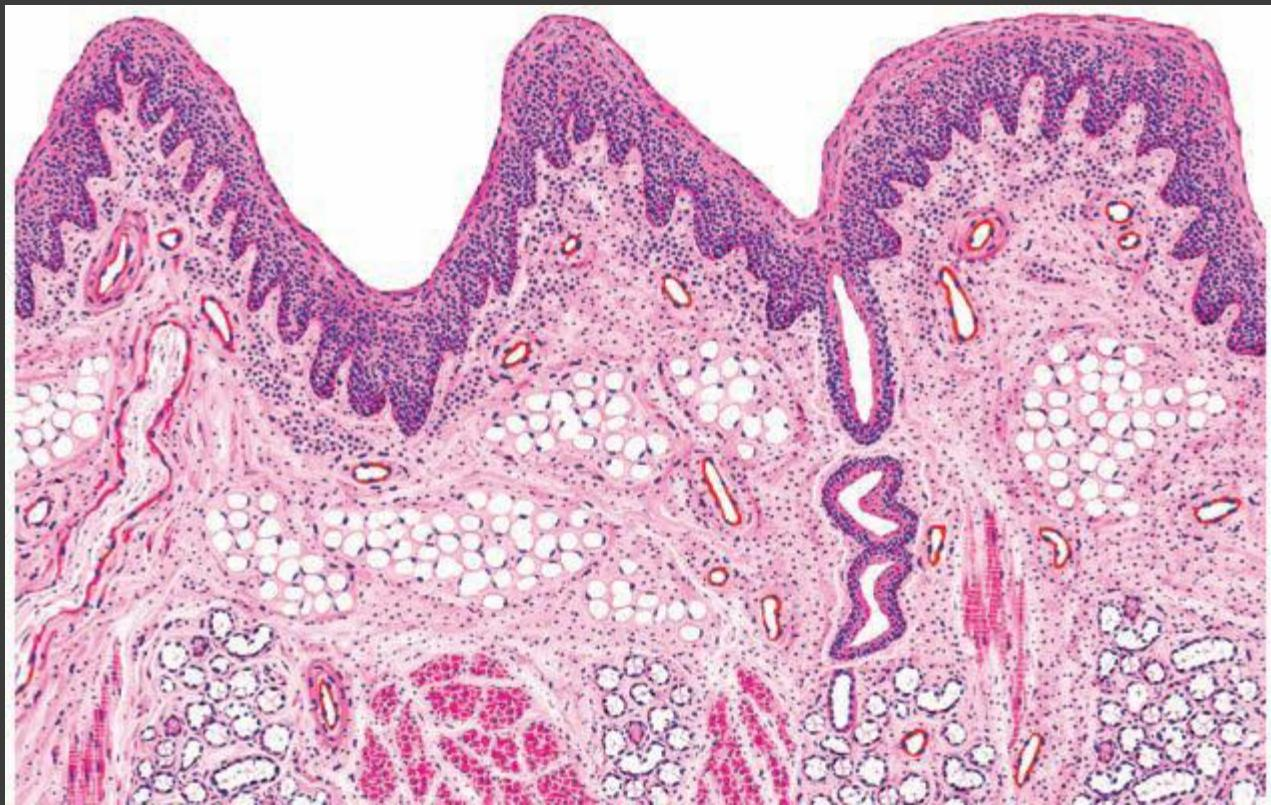

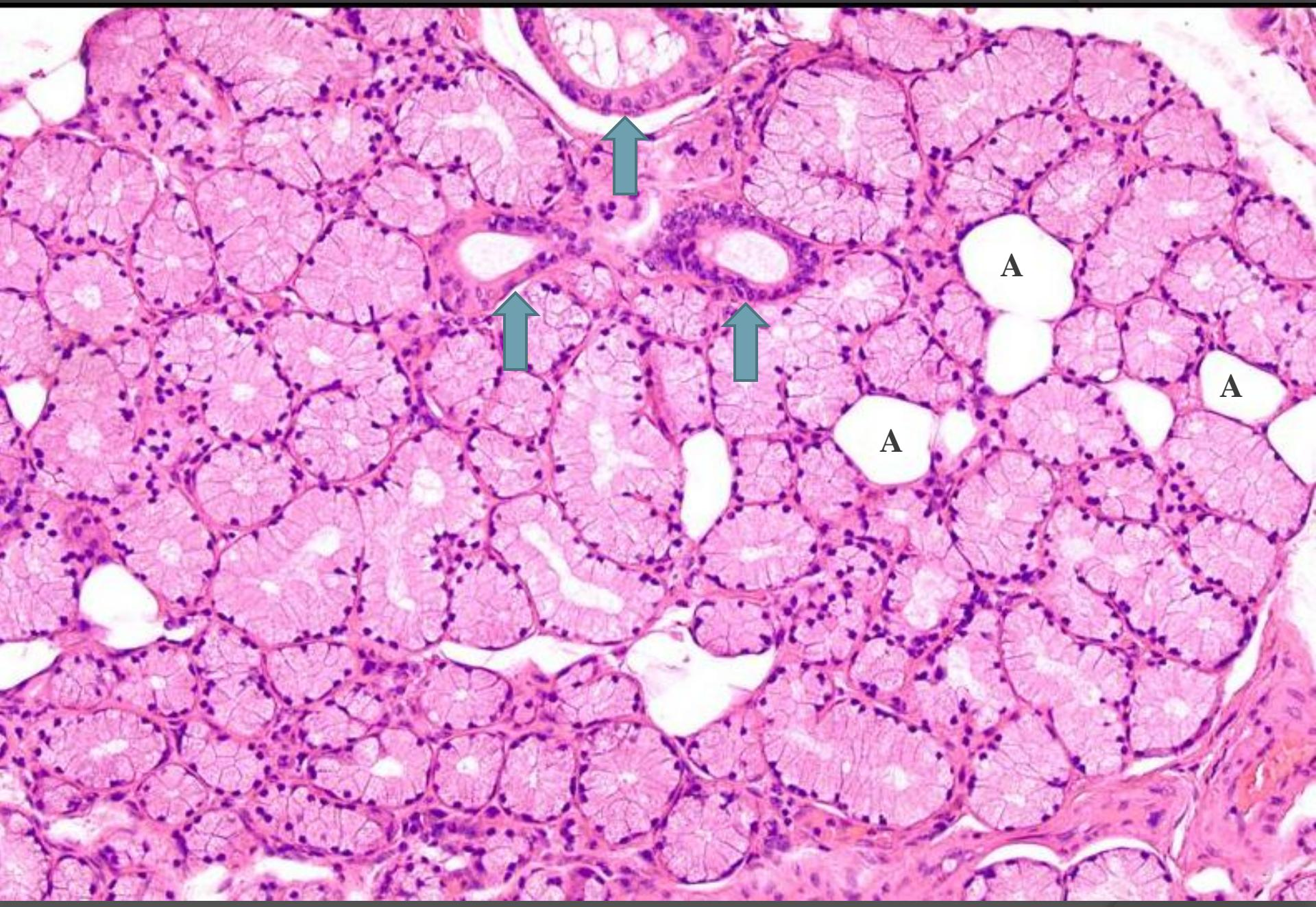

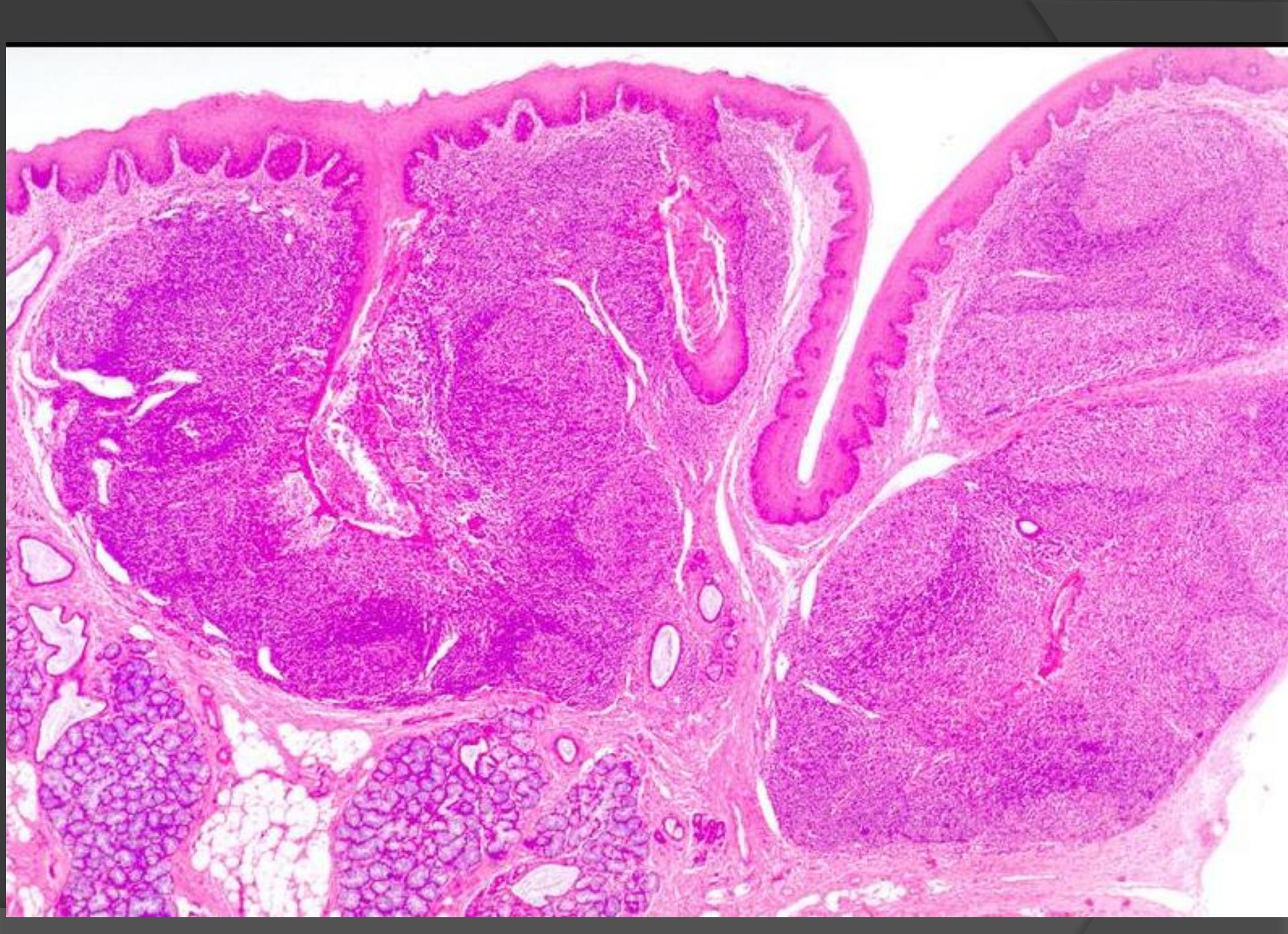

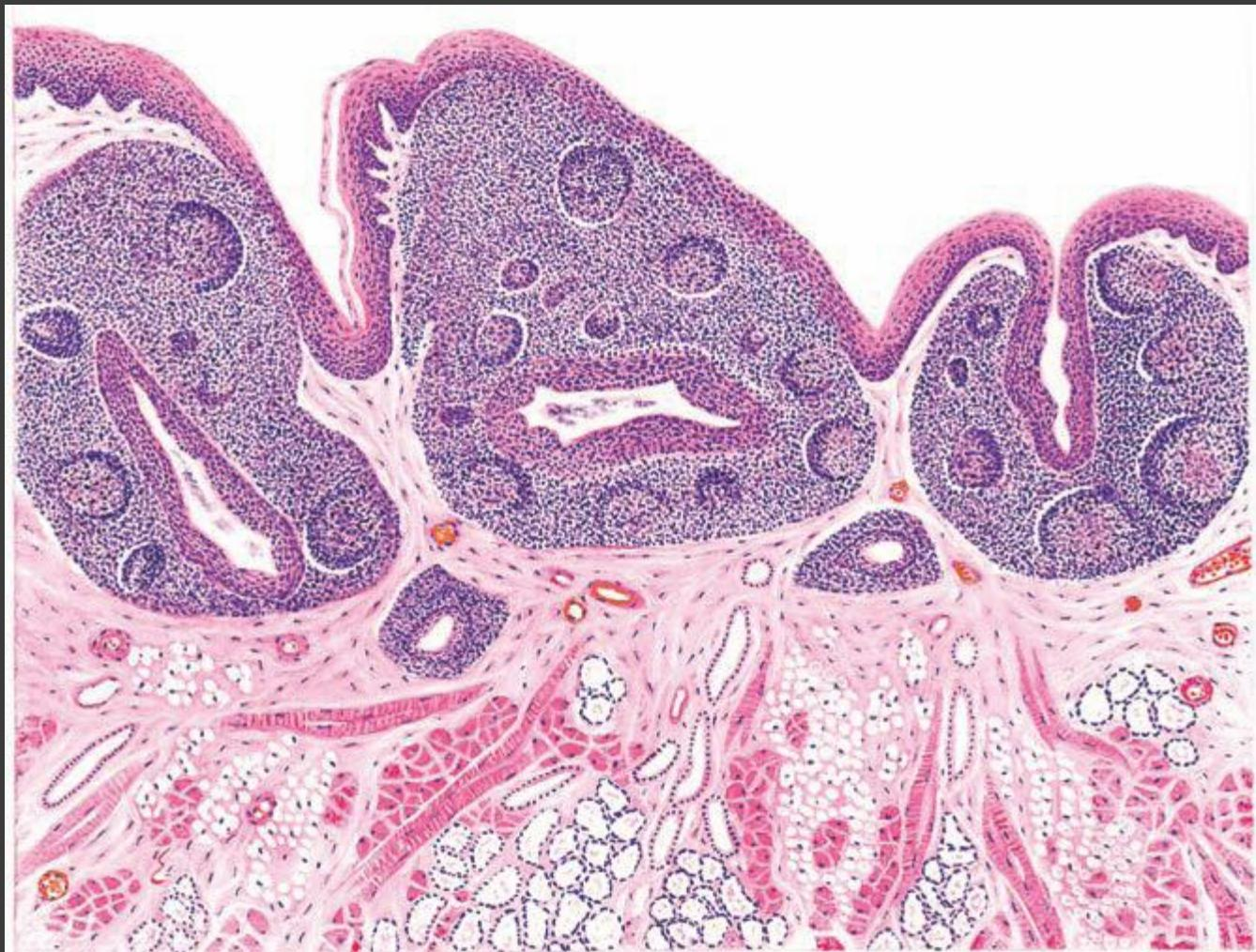

Salivary Glands

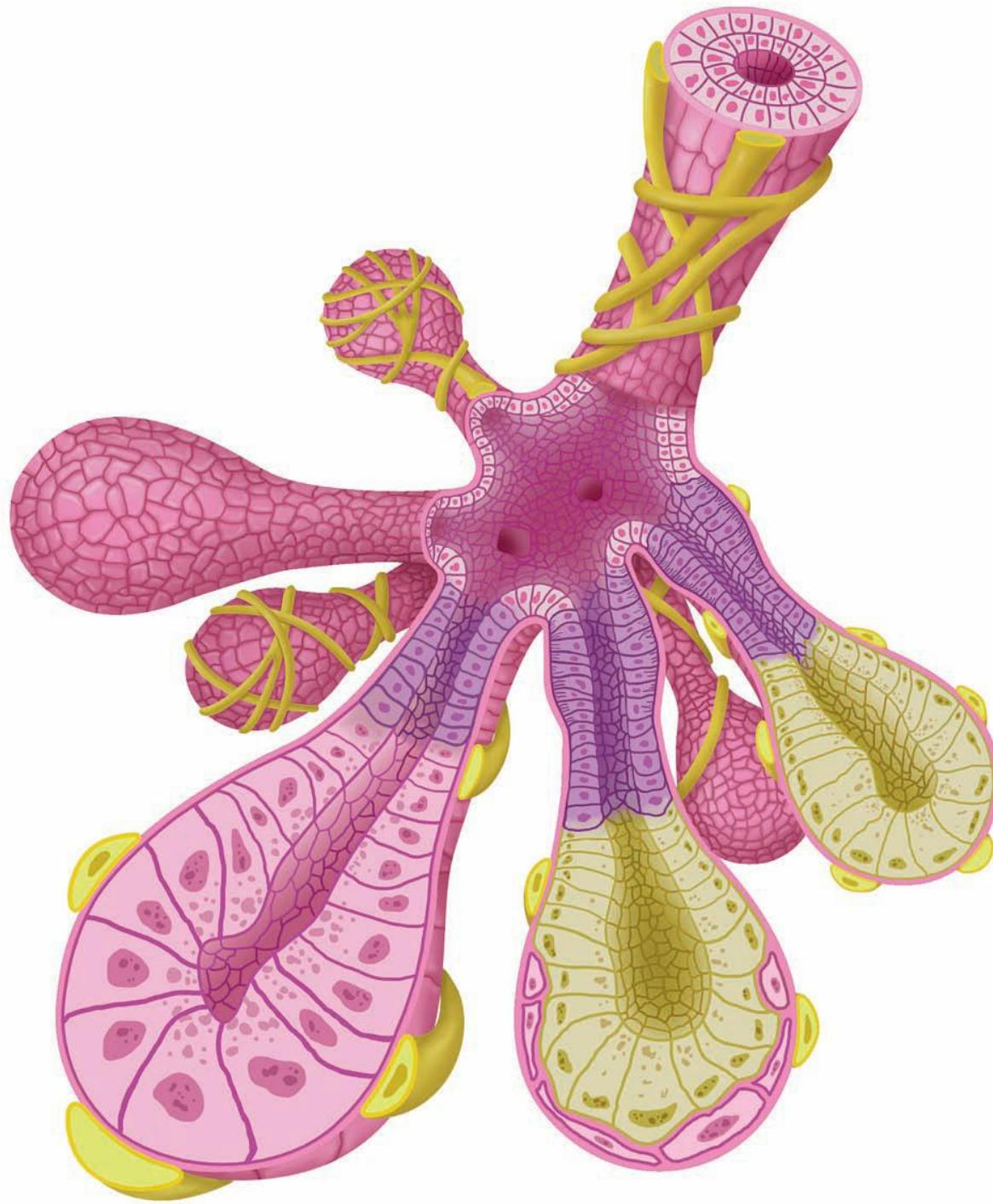

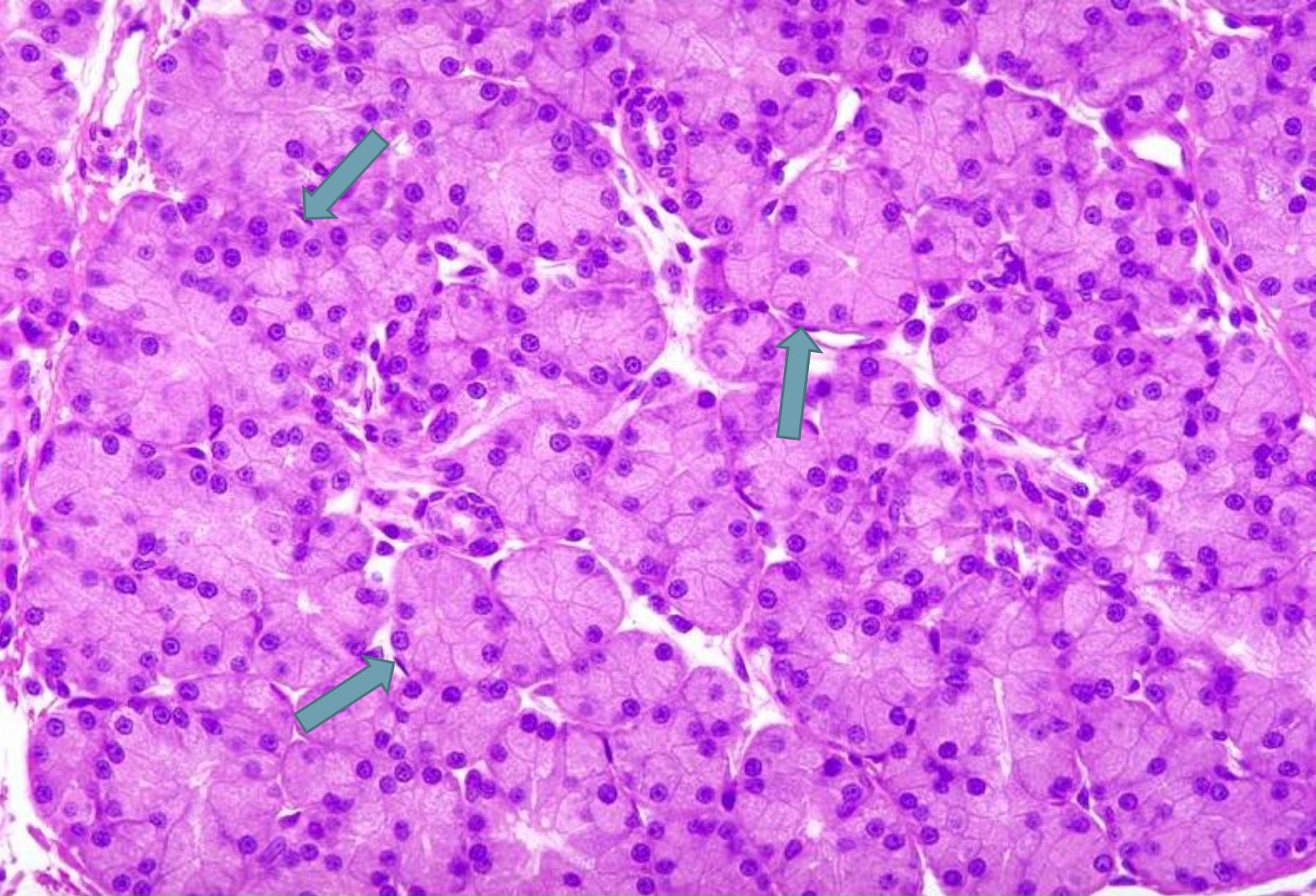

Parotid gland

Blue arrow: myoepithelial cell

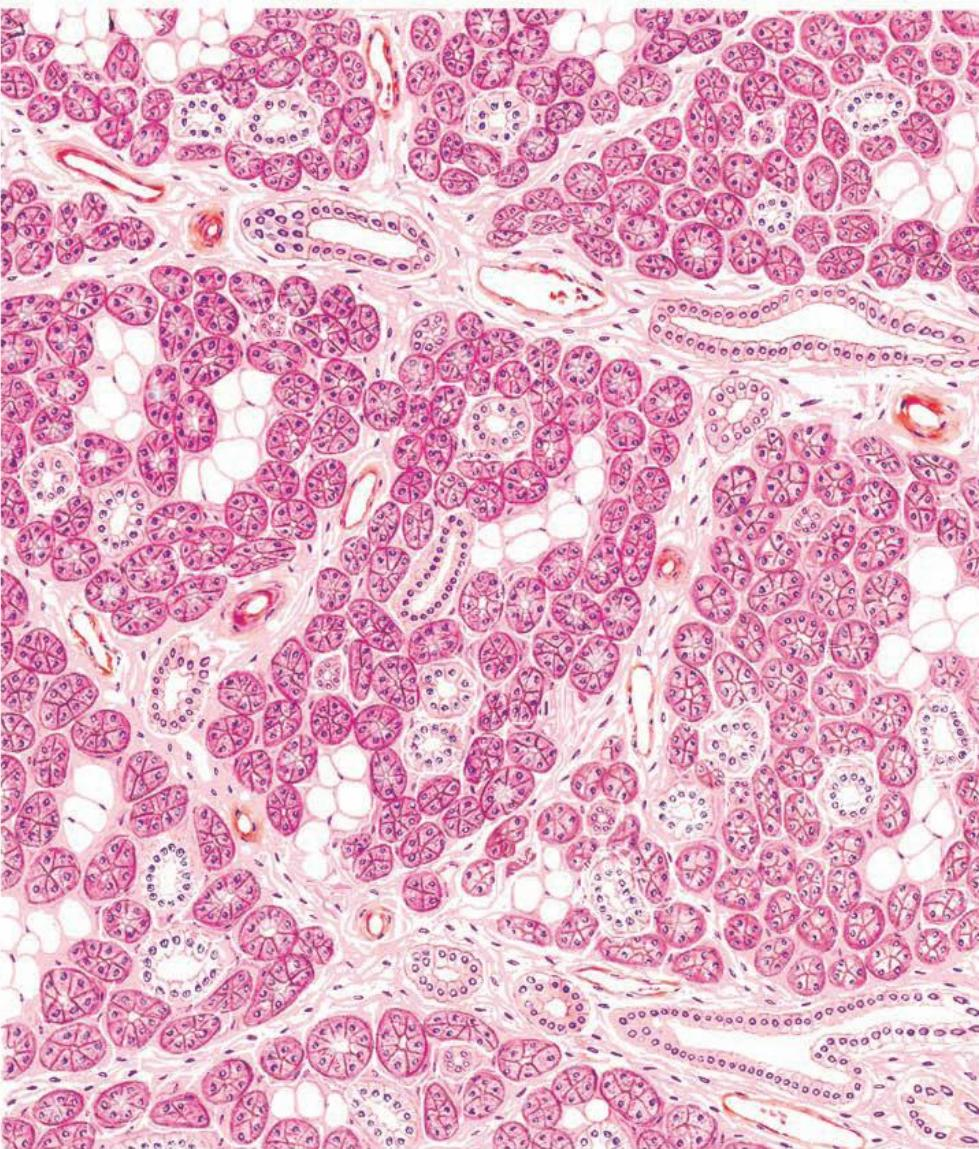

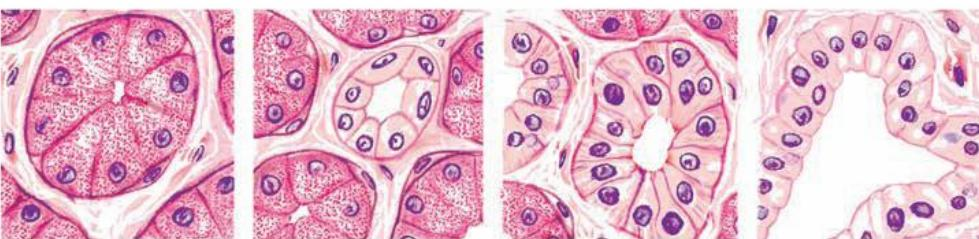

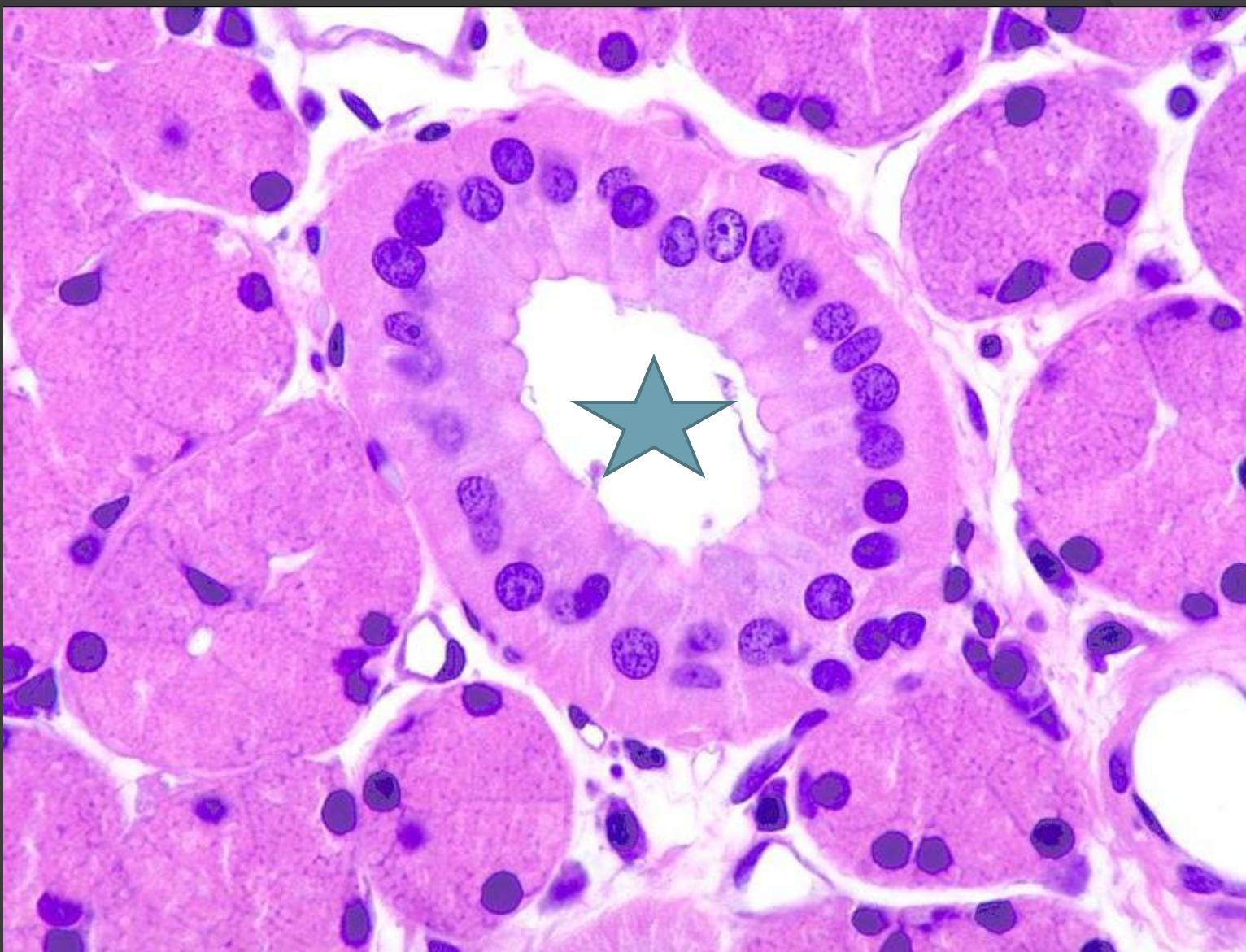

Striated duct

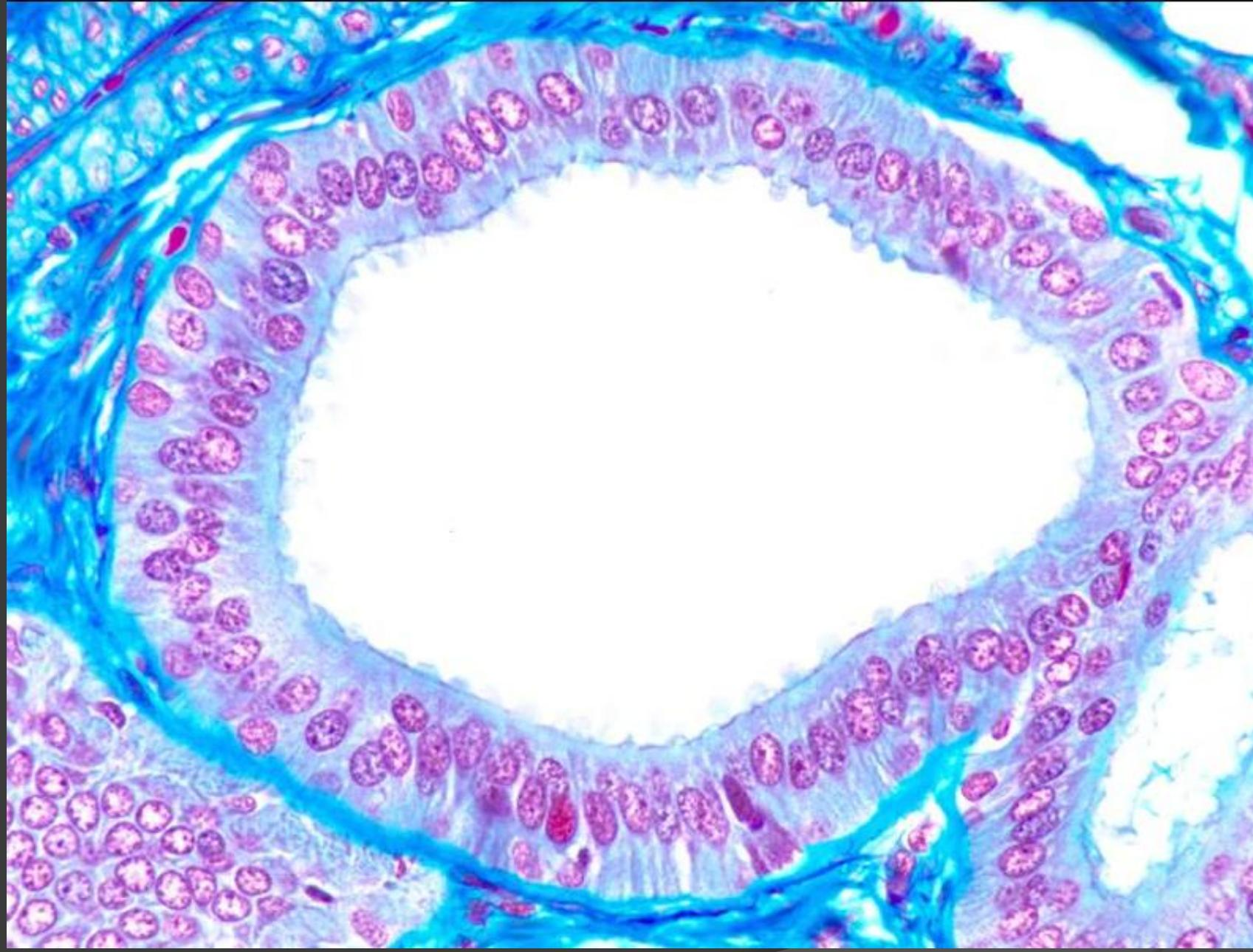

Interlobular duct

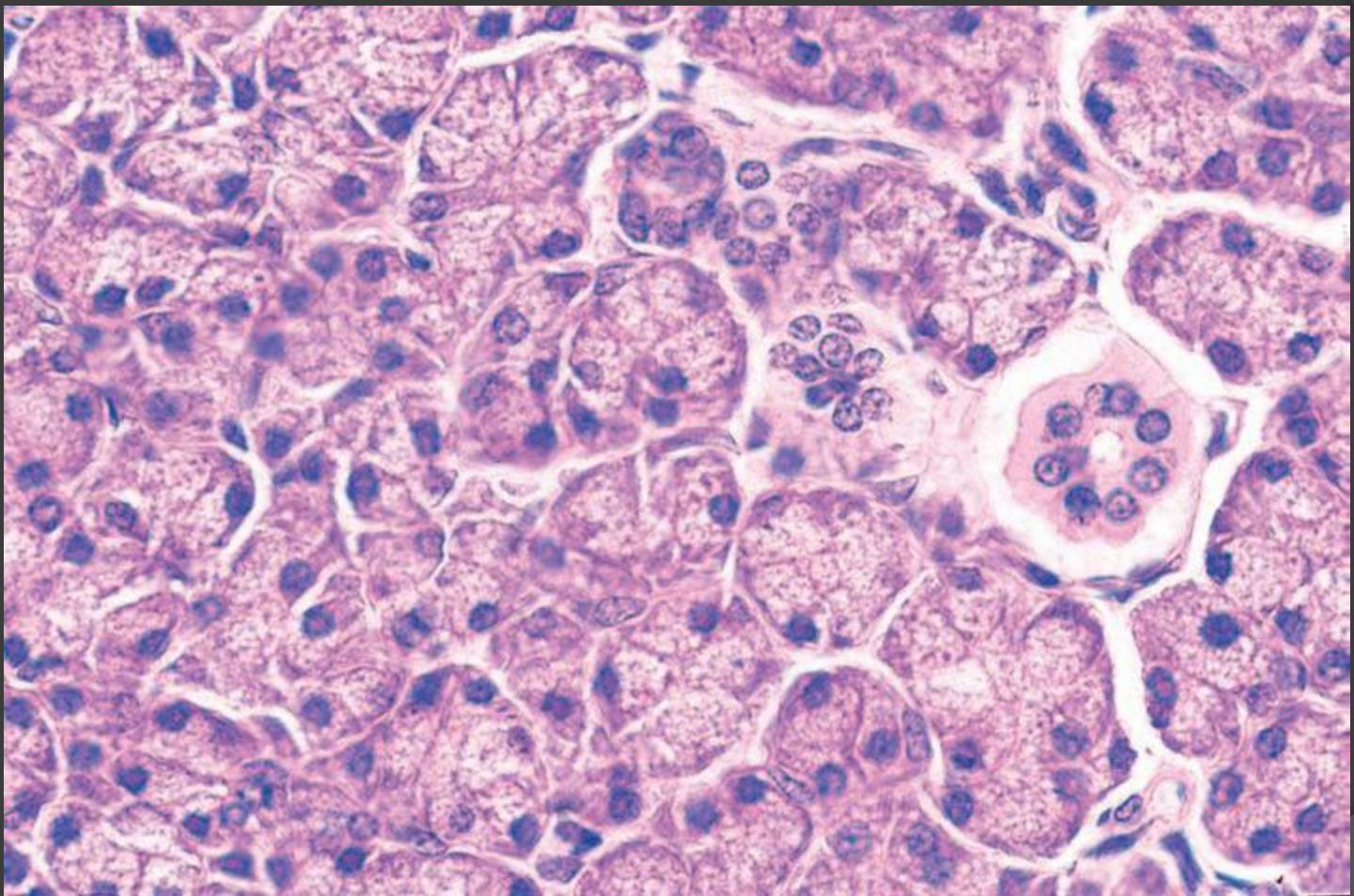

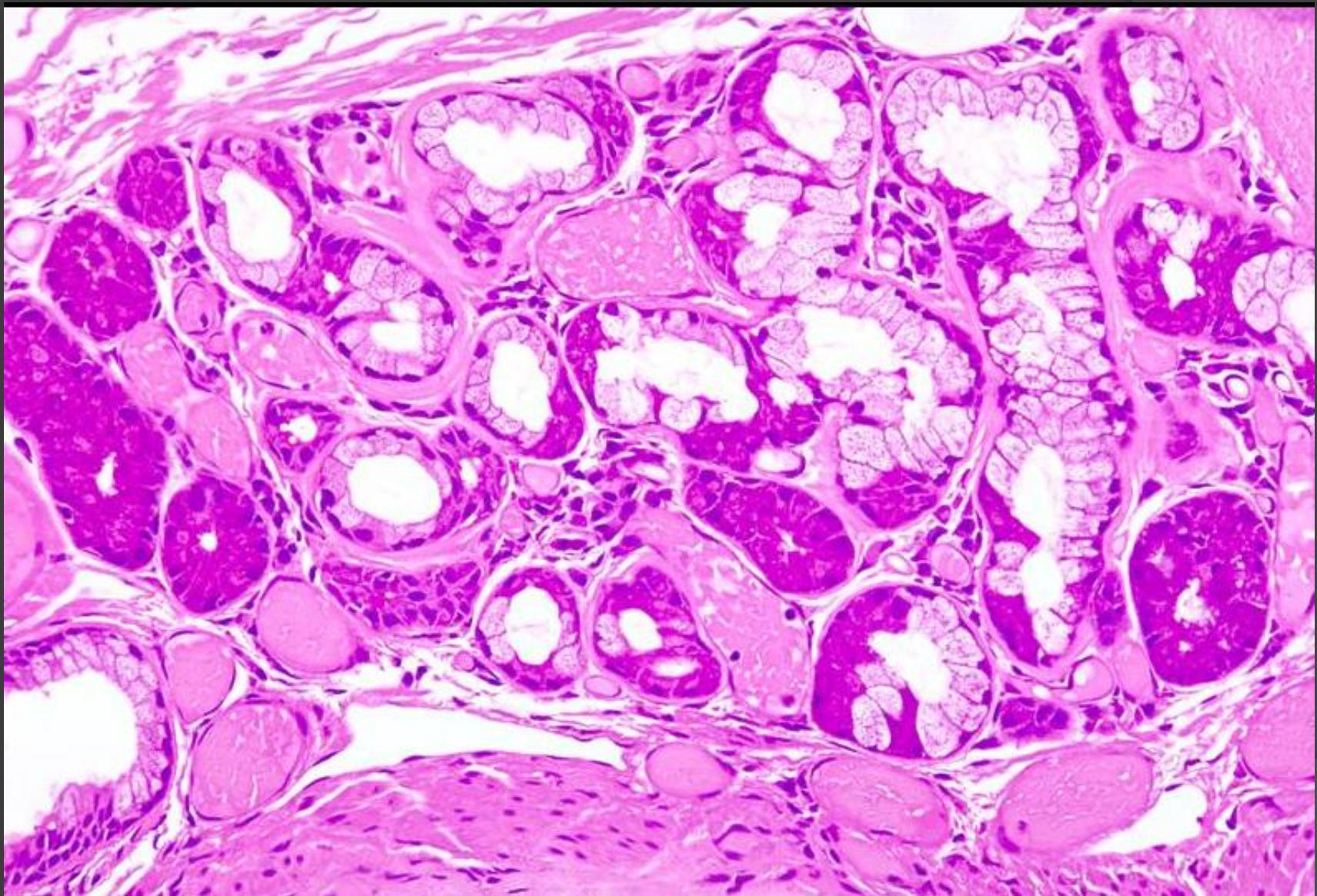

Submandibular salivary gland

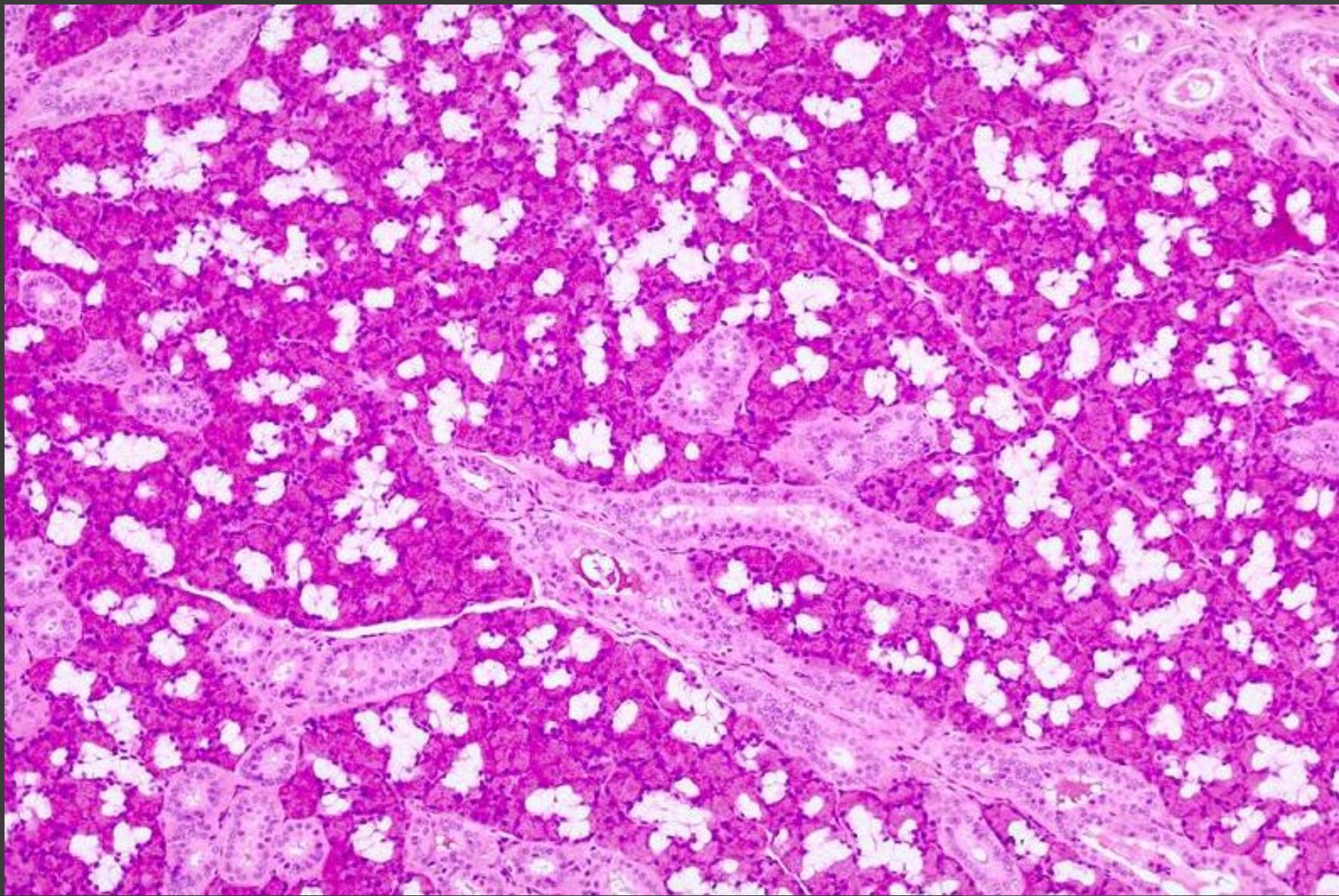

Submandibular salivary gland





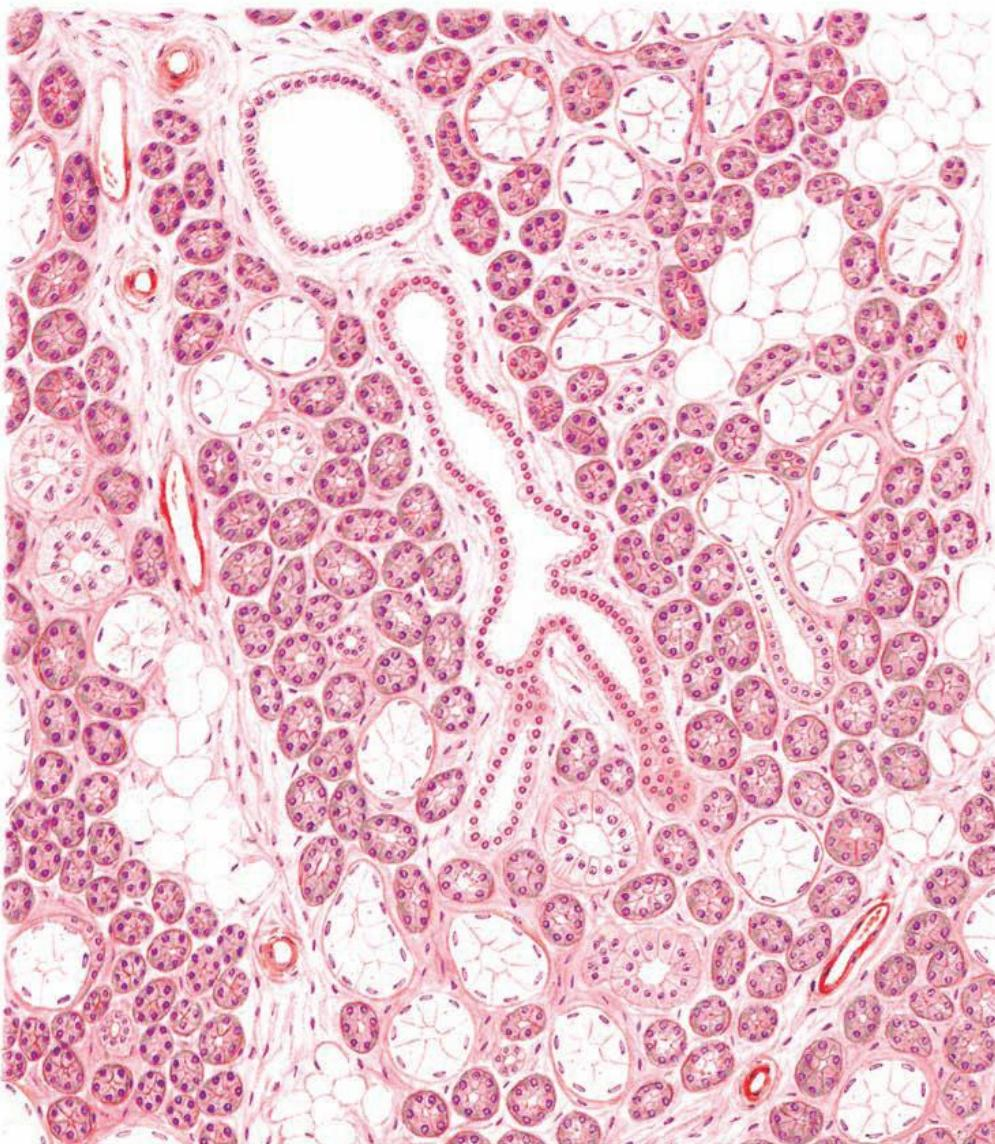

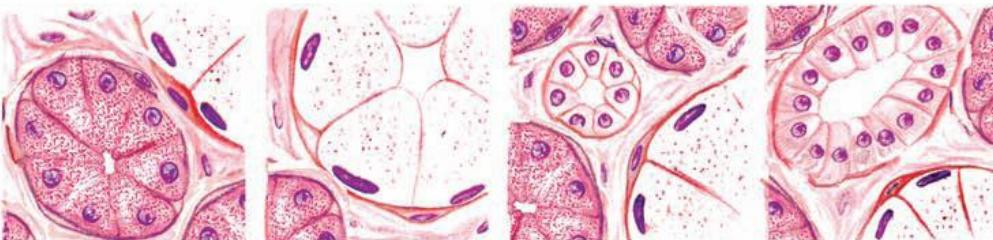

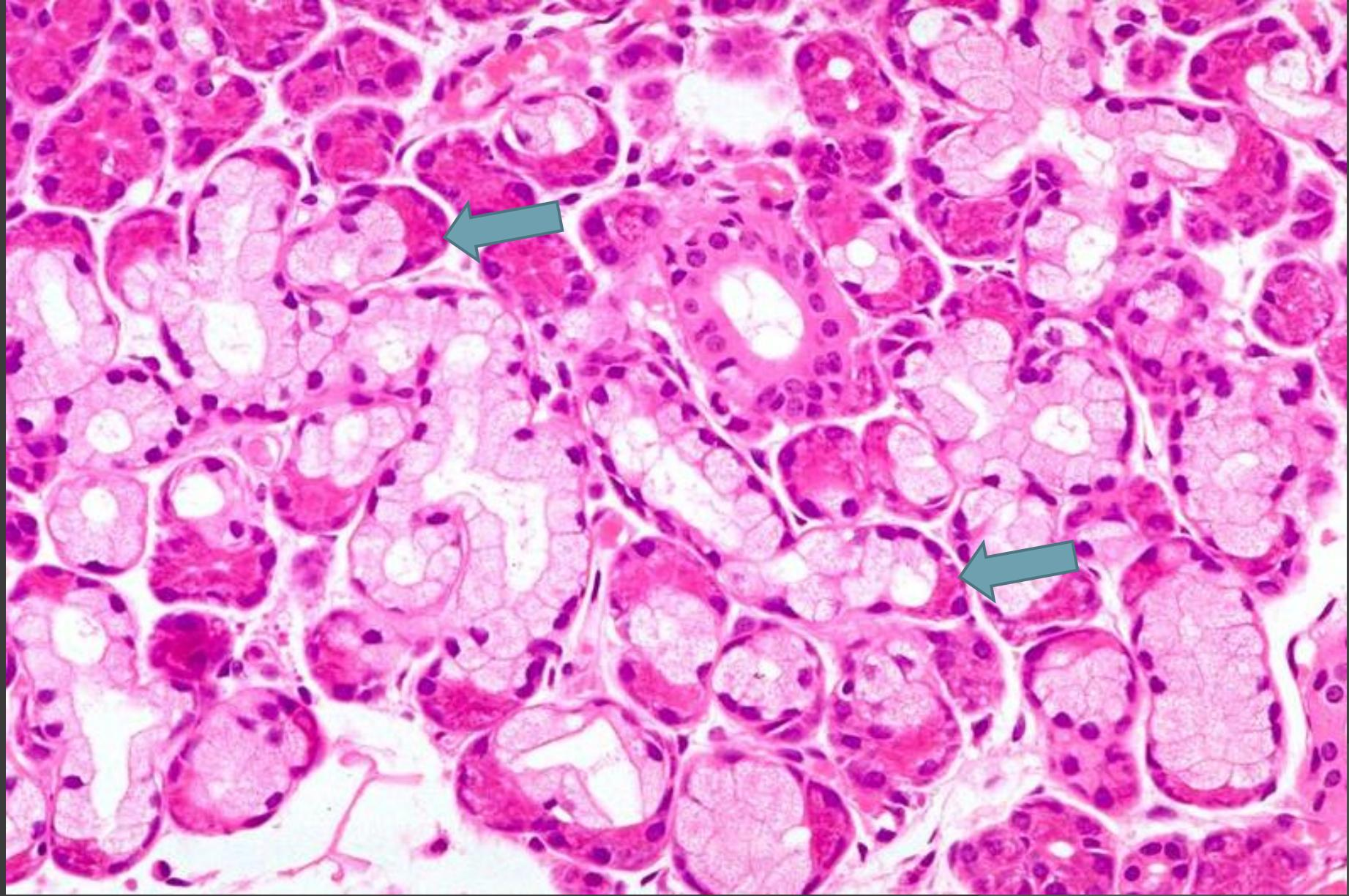

Blue arrows: serous demilunes



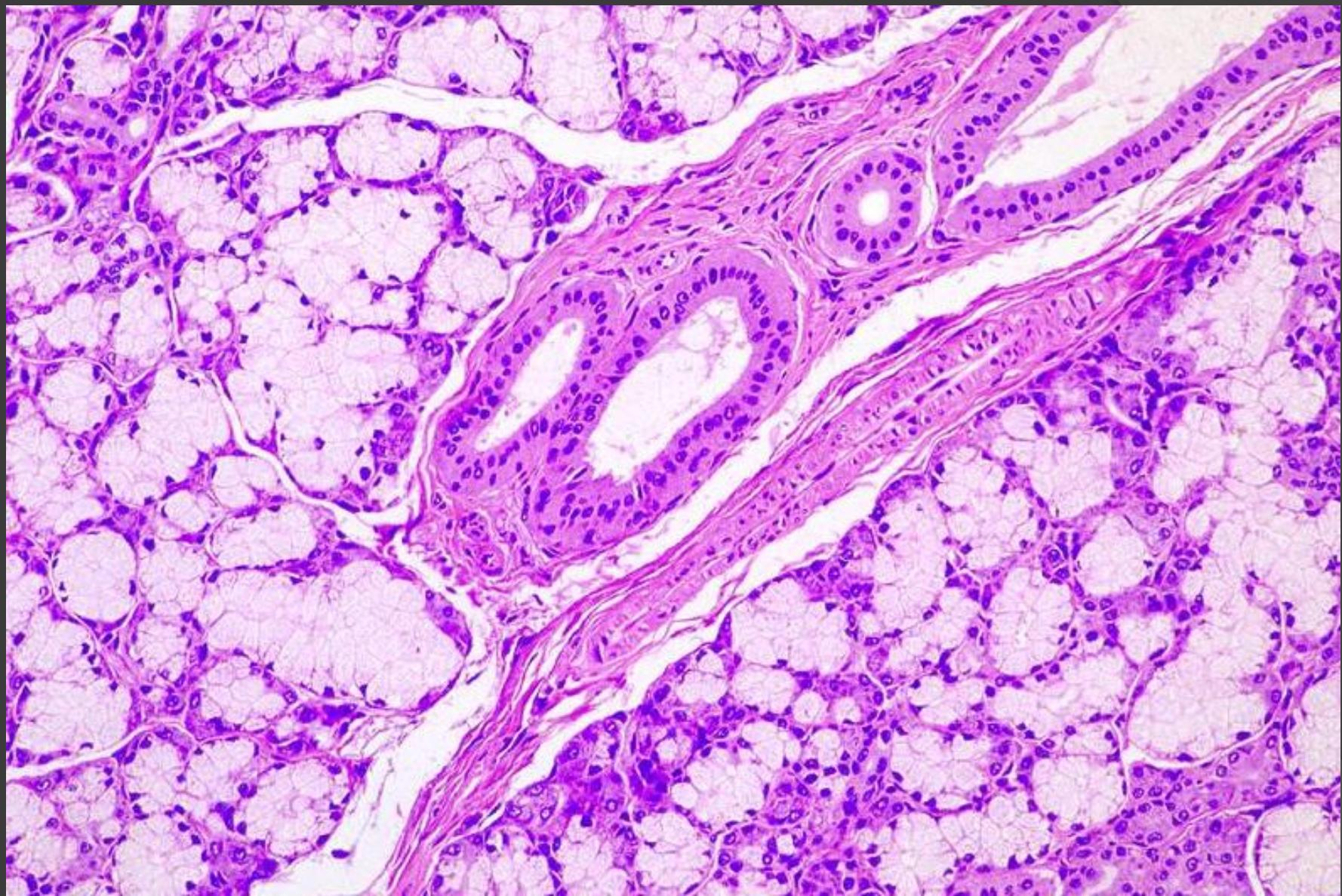

Sublingual salivary gland

